Supplementary Figure



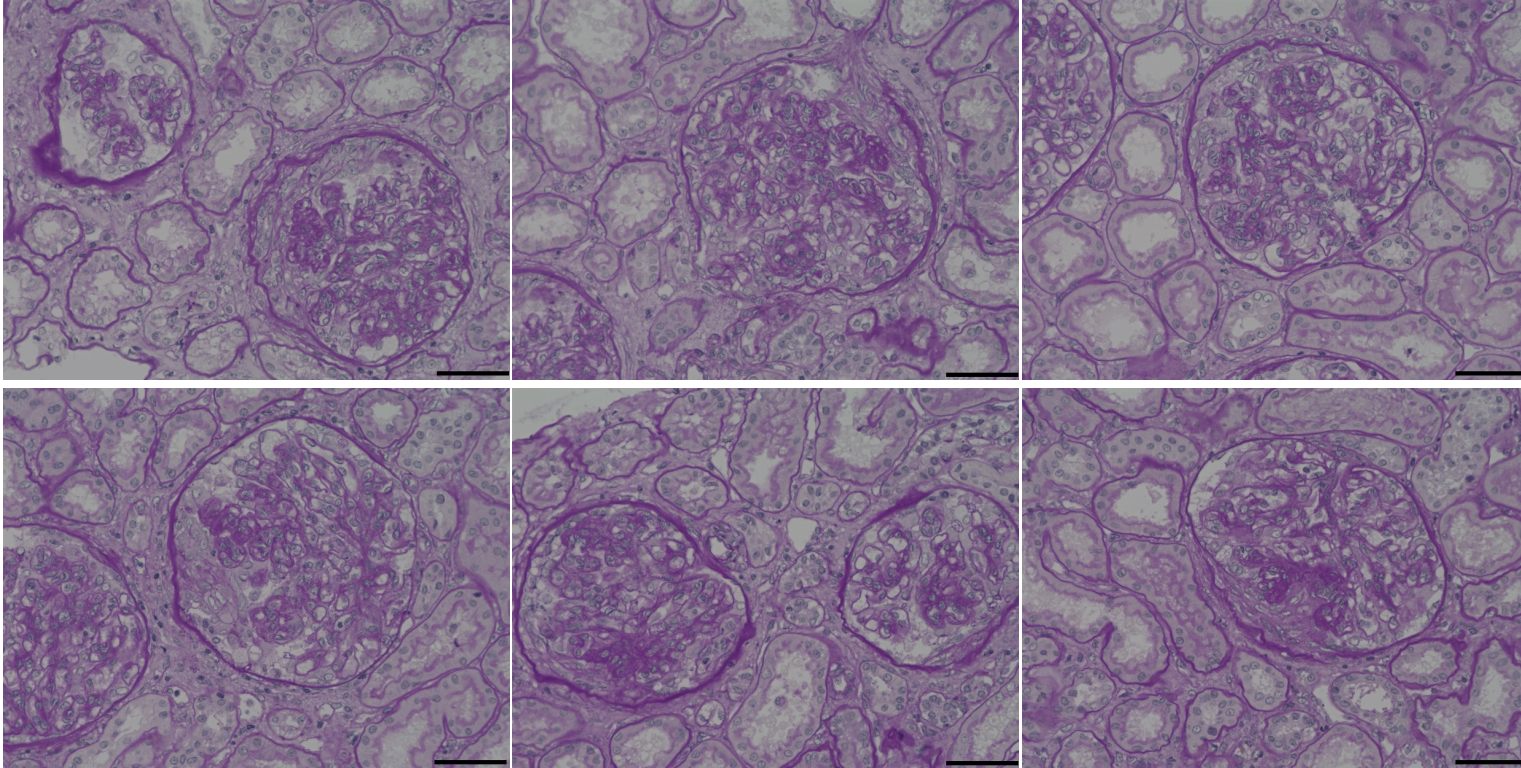

Supplementary Figure
Representative renal histological images of Periodic acid-Schiff staining ($400\times$ magnification).
Scale bars, 50 μm .