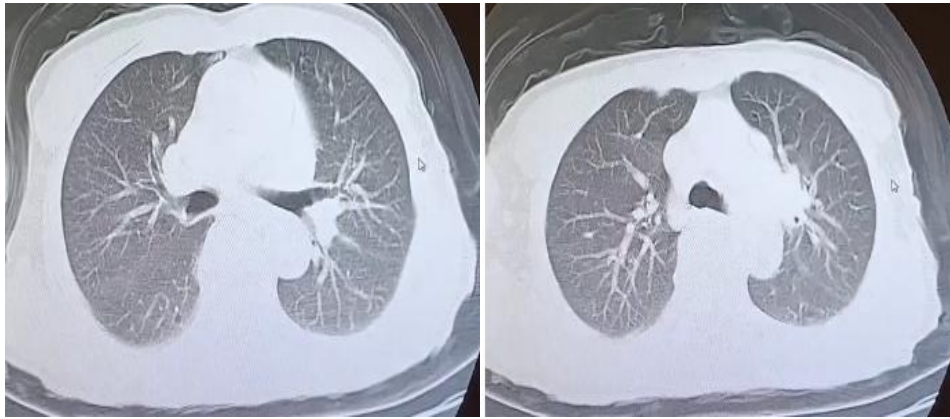
Supplement Fig.1

CT scan of the chest showed mild pendulous inflammation in both lungs and a mild enlargement of the heart.



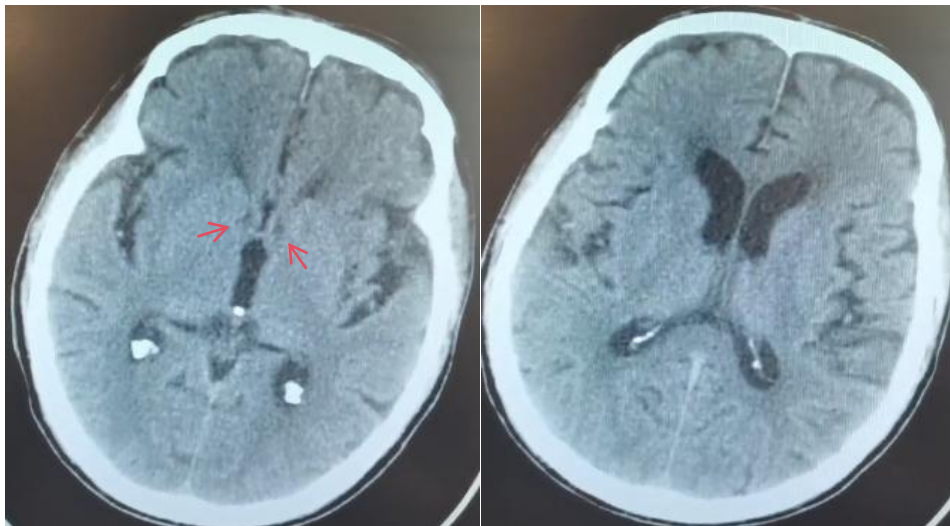

Supplement Fig.2

CT scan of the head showed bilateral lacunar cerebral infarction in the basal ganglia region, with demyelination of the white matter.



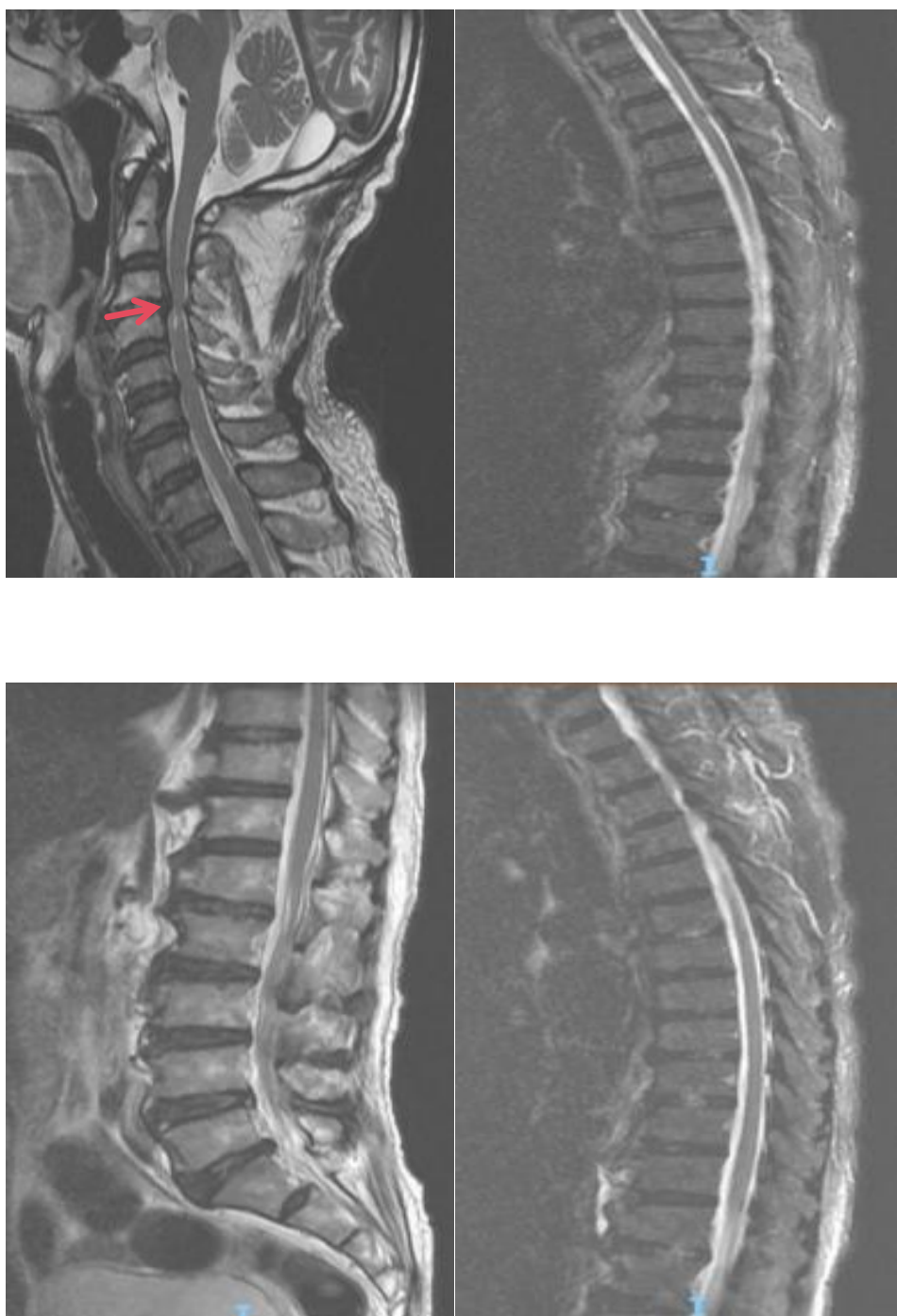

Supplement Fig.3

A cervical MRI scan showed degeneration and herniation of the cervical intervertebral discs and degeneration of the spinal cord at the C3/4 level.

