

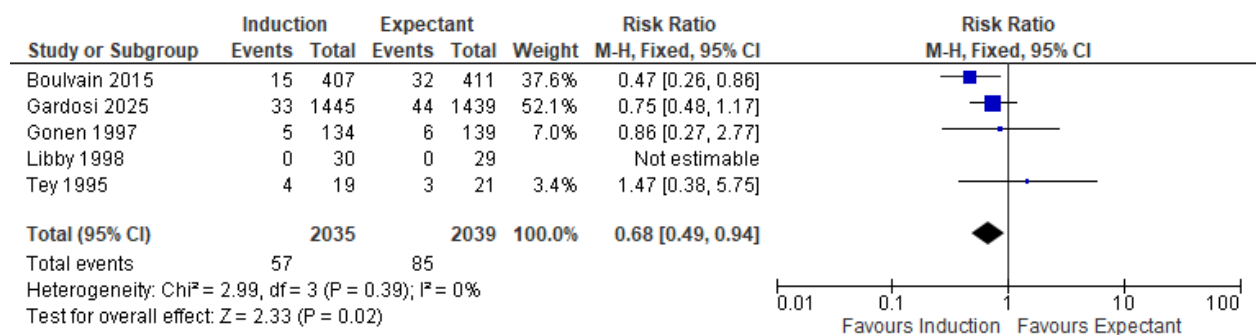


Figure 1 Caesarean Section

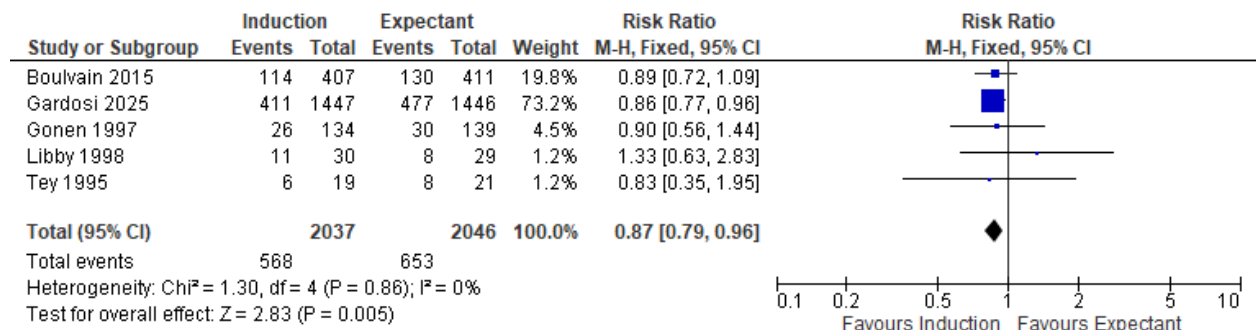

Figure 2 Shoulder Dystocia



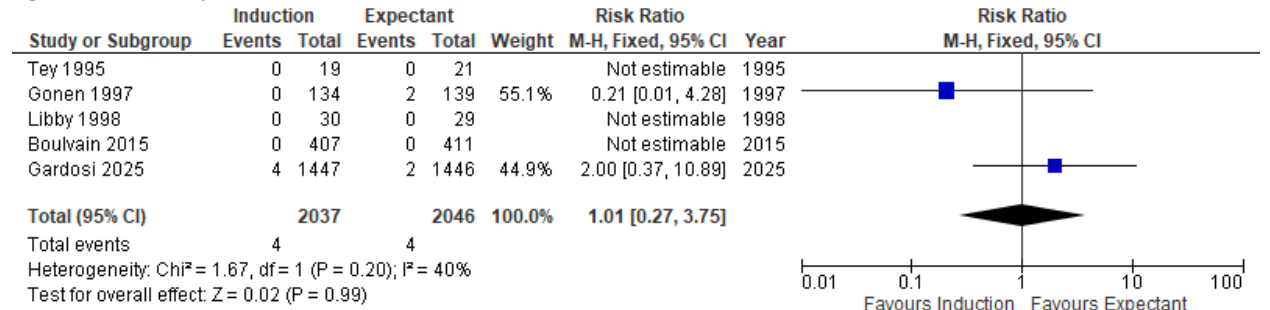

Figure 3 Brachial Plexus Injury

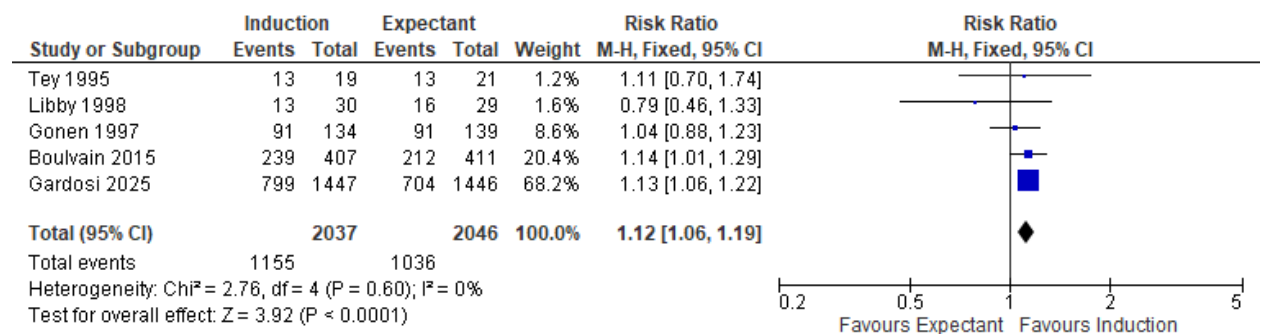

Figure 4 Spontaneous Delivery

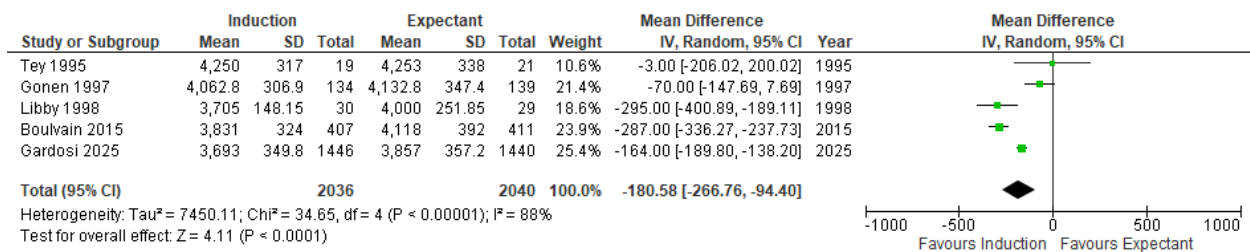

Figure 5 Mean Birth Weight



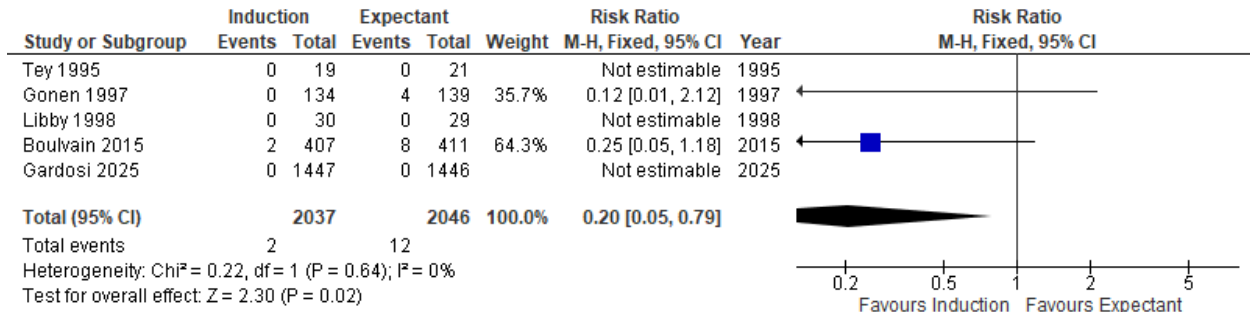

Figure 6 Fractures

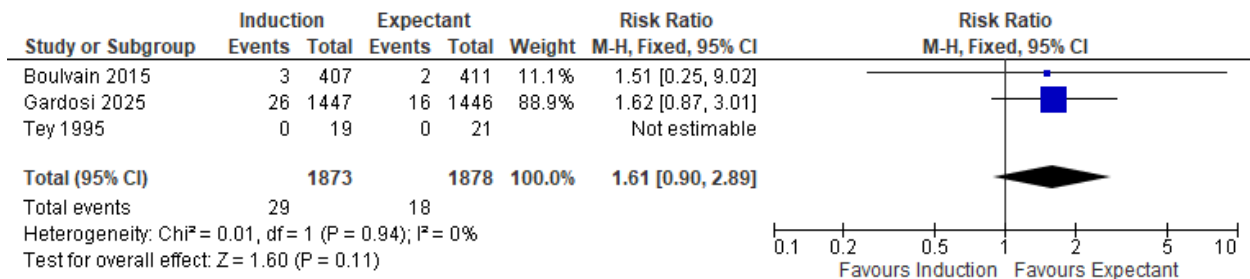

Figure 7 Low Apgar Score

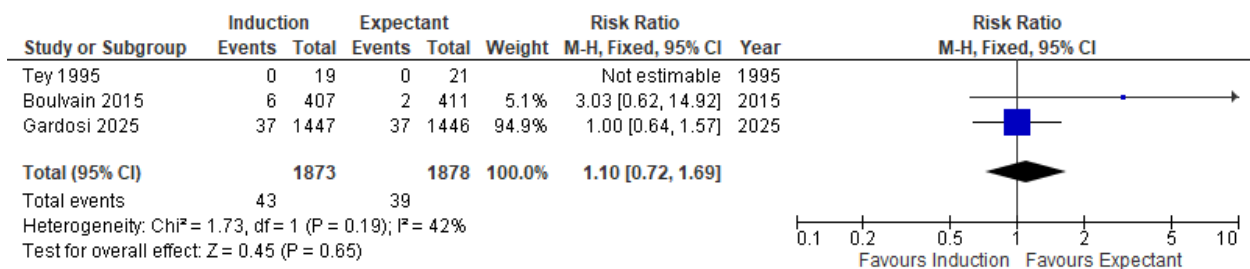

Figure 8 Third- and Fourth-Degree Anal Sphincter Tear