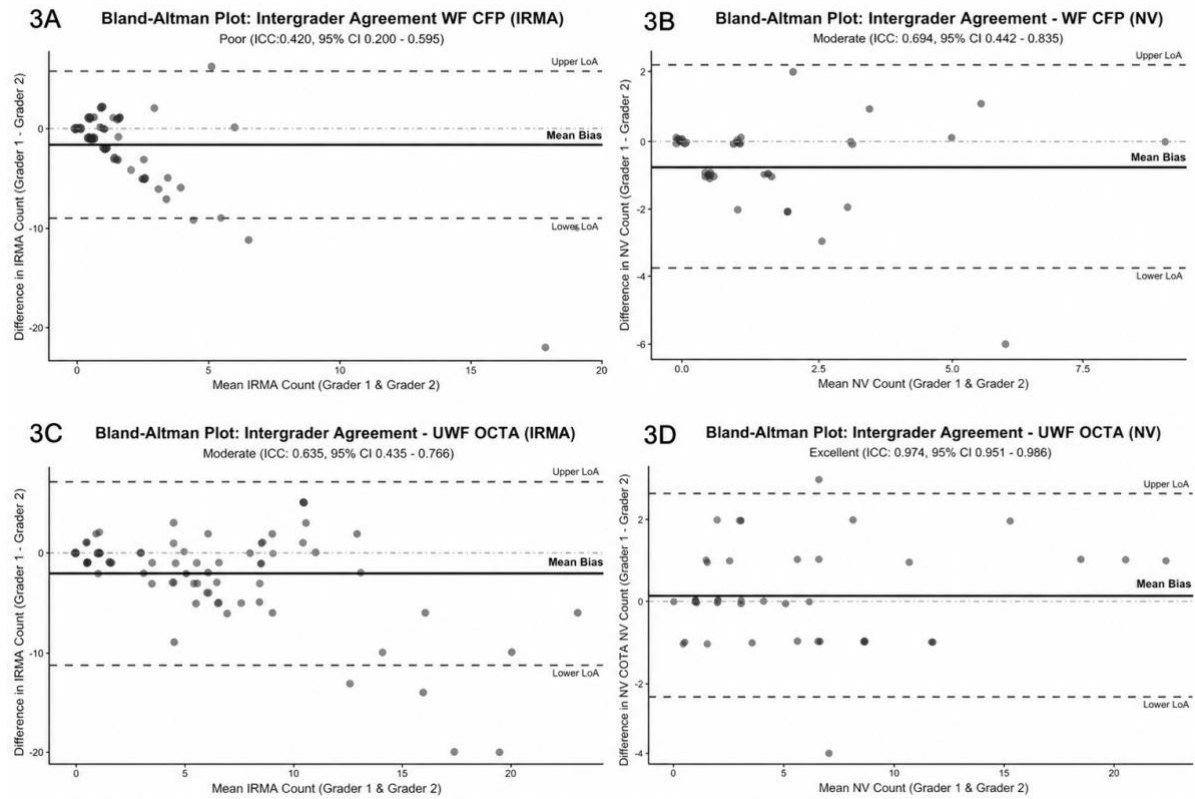




Supplementary Figure 3: Combined Bland-Altman plots depicting intergrader agreement across WF CFP (3A & 3B) and UWF OCTA (3C & 3D) for both lesion types. WF: Widefield, CFP: Colour Fundus Photography, UWF OCTA: Ultra-widefield Optical Coherence Tomography Angiography, IRMA: Intraretinal microvascular abnormality, NV: Neovascularization, NPDR: Non-proliferative Diabetic Retinopathy, PDR: Proliferative Diabetic Retinopathy