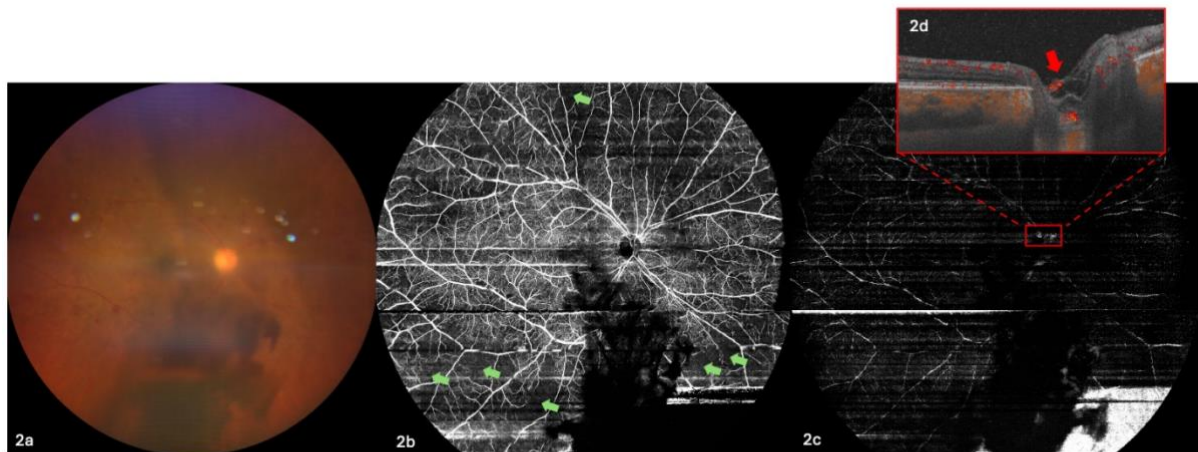




Supplementary Figure 2: Multimodal imaging of Exclusion Case 3: 2a) WF CFP with vitreous haemorrhage, supporting a differential diagnosis of PDR; 2b) En face ARL slab UWF OCTA: Patchy nonperfusion areas (green arrows) with IRMAs; 2c) En face VRI slab UWF OCTA: NV at the Optic Disc (red box); 2d) Corresponding structural B-scan with flow overlay through the disc: a bridging fibrovascular tissue consistent with NVD and confirming diagnosis of PDR (red arrow). WF CFP: Widefield Colour Fundus Photo; ARL: All-retinal Layer; UWF OCTA: Ultrawide-field Optical Coherence Tomography Angiography; IRMA: Intraretinal Microvascular Abnormality; NV: neovascularization; VRI: Vitreoretinal Interface; PDR: Proliferative Diabetic Retinopathy