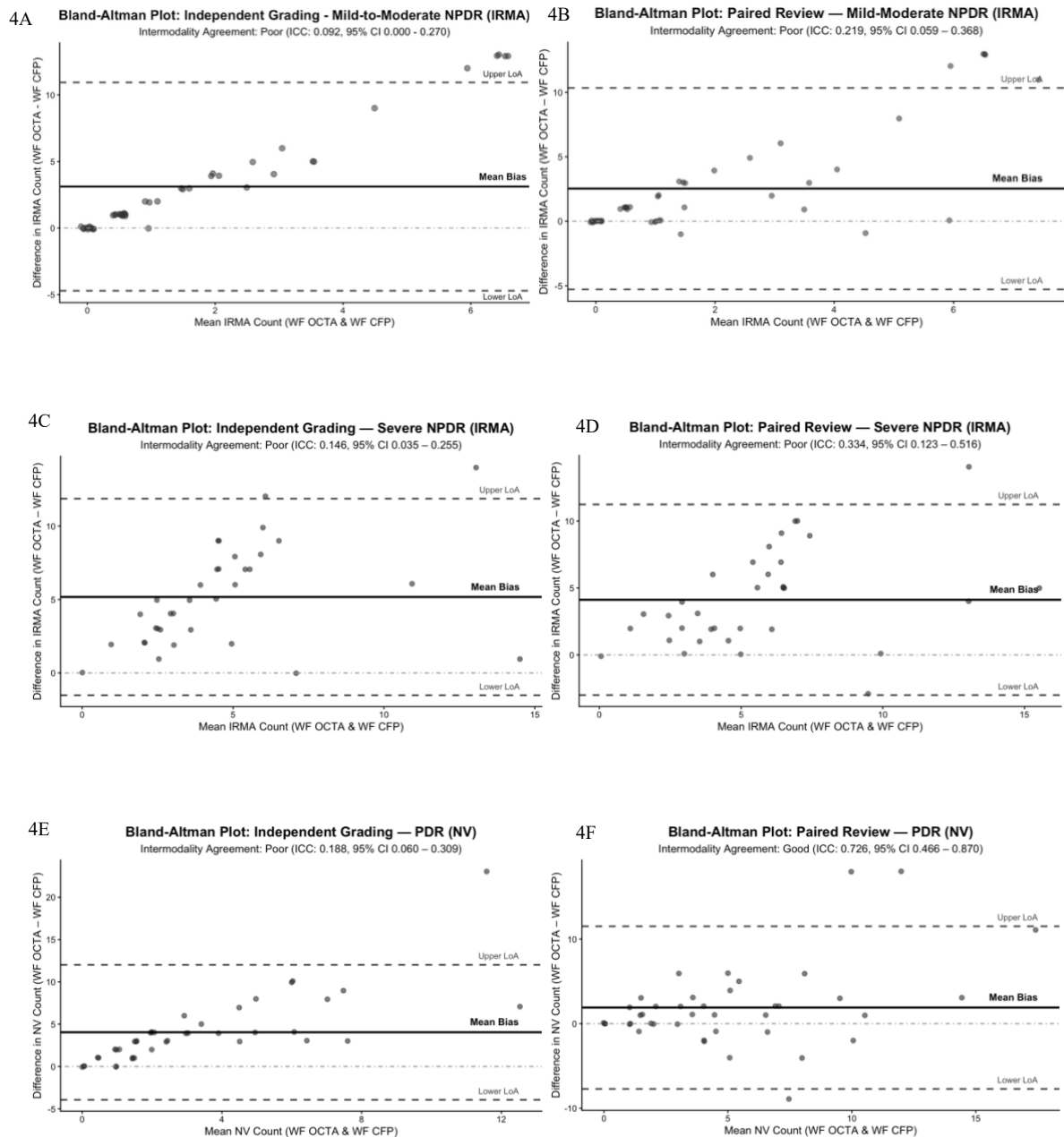




Supplementary Figure 4: Combined Bland-Altman plots depicting inter-modality agreement between WF CFP and UWF OCTA in the detection of IRMA and NV during independent grading (4A, 4C & 4E) and paired review (4B, 4D & 4F) across mild-to-moderate NPDR (4A, 4B), severe NPDR (4C, 4D) and PDR (4E, 4F). WF: Widefield, CFP: Colour Fundus Photography, UWF OCTA: Ultrawide-field Optical Coherence Tomography Angiography, IRMA: Intraretinal microvascular abnormality, NV: Neovascularization NPDR: Non-proliferative Diabetic Retinopathy, PDR: Proliferative Diabetic Retinopathy