Abdominal Ultrasound Session Pretest

1. Which is not one of the four major anatomical areas examined during FAST?
 - a. Morison's Pouch
 - b. Perisplenic view
 - c. Subxiphoid pericardial window
 - d. Retroperitoneal recess
 - e. Suprapubic window (pouch of Douglas)
2. Extended FAST (e-FAST) includes what additional view(s)?
 - a. Bilateral Hemithoraces
 - b. Bilateral upper anterior chest wall
 - c. Abdominal Aorta
 - d. A and B
 - e. All of the above
3. Which of the following is not an indication of abdominal ultrasound?
 - a. Concern for intra-abdominal blood loss from another source
 - b. Trauma
 - c. Atypical right-sided chest pain or shoulder pain
 - d. Constipation for extended period of time
4. Select the best ultrasound probe to use for an abdominal ultrasound.
 - a. Low-frequency curvilinear probe
 - b. High-frequency linear probe
 - c. Phased array probe

Label this right upper quadrant image:



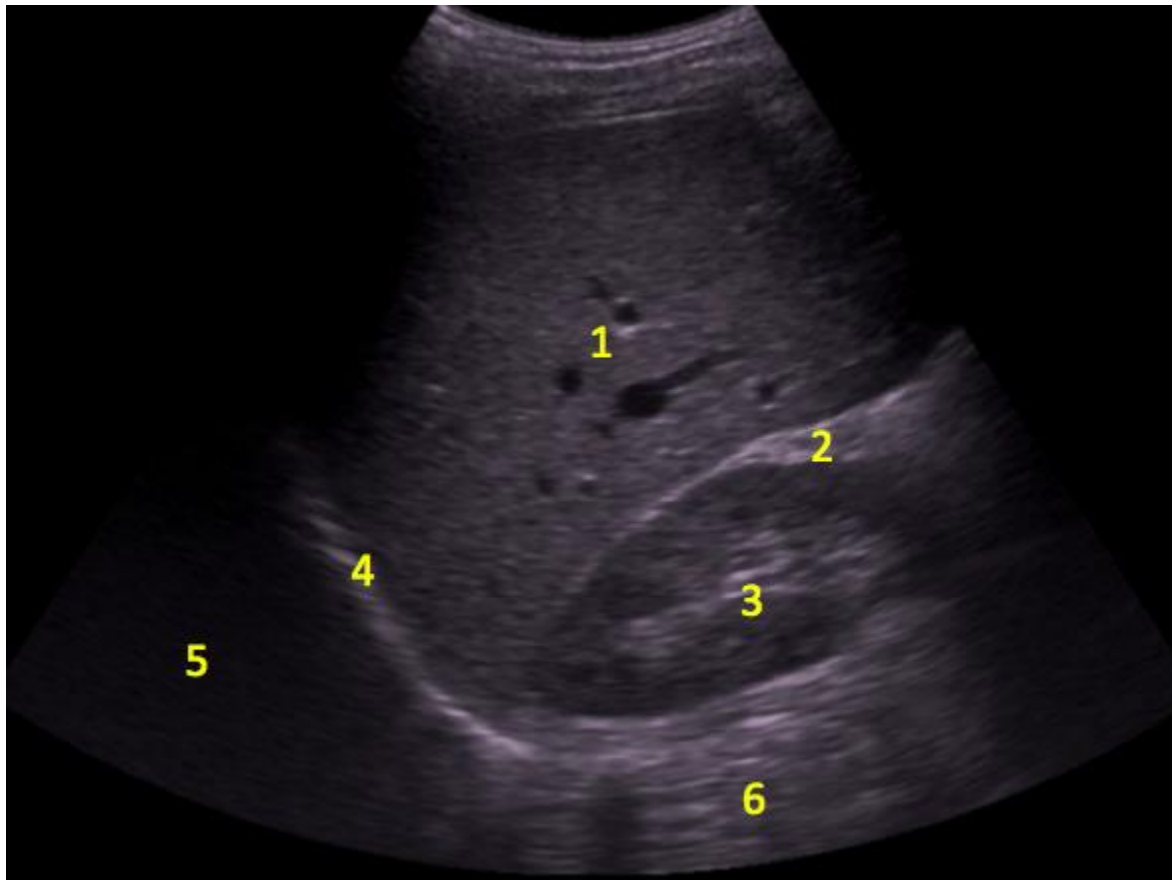

1. _____
2. _____
3. _____
4. _____
5. _____
6. _____

Label this image:



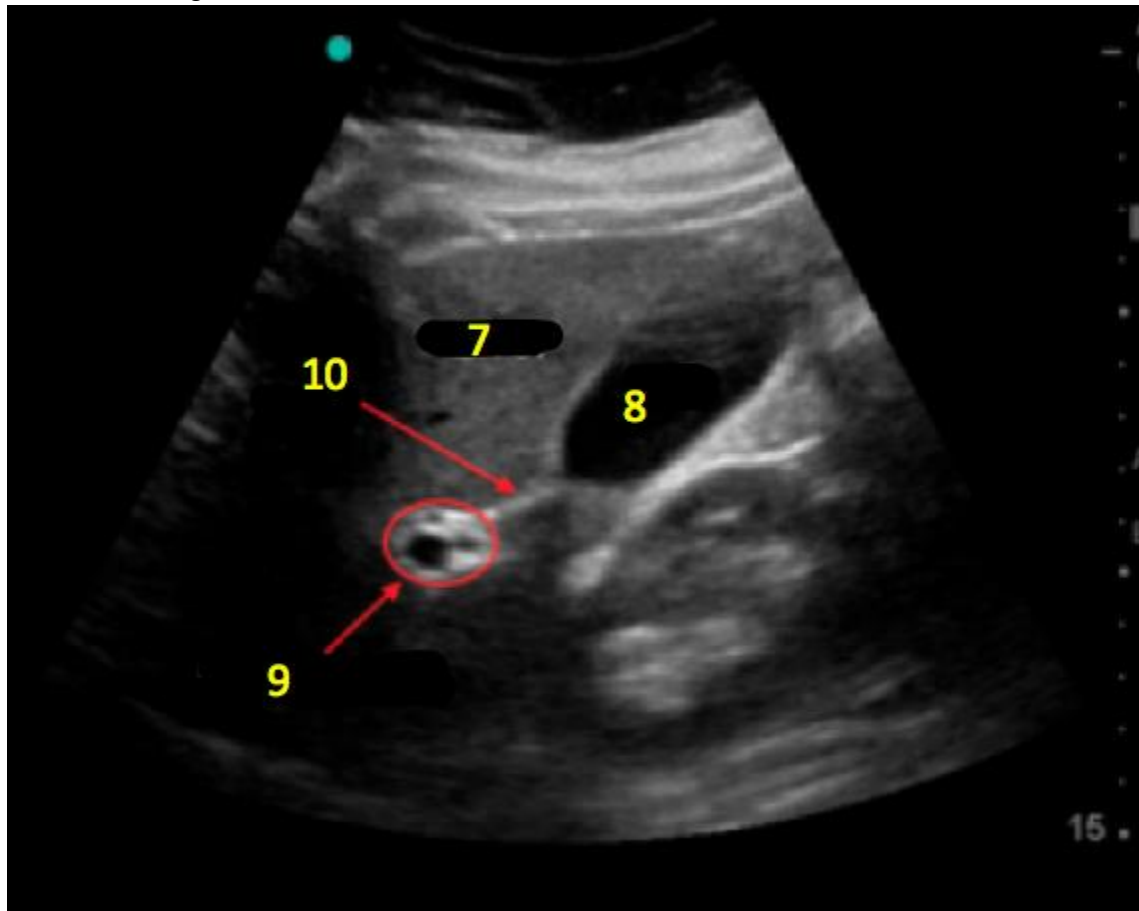

7. _____

8. _____

9. _____

10. _____