

Station:EKG

Data interpretation

Time: 5 min

Type: must to learn ☒

Nice to learn

"Based on the provided electrocardiograms, please write your diagnosis."



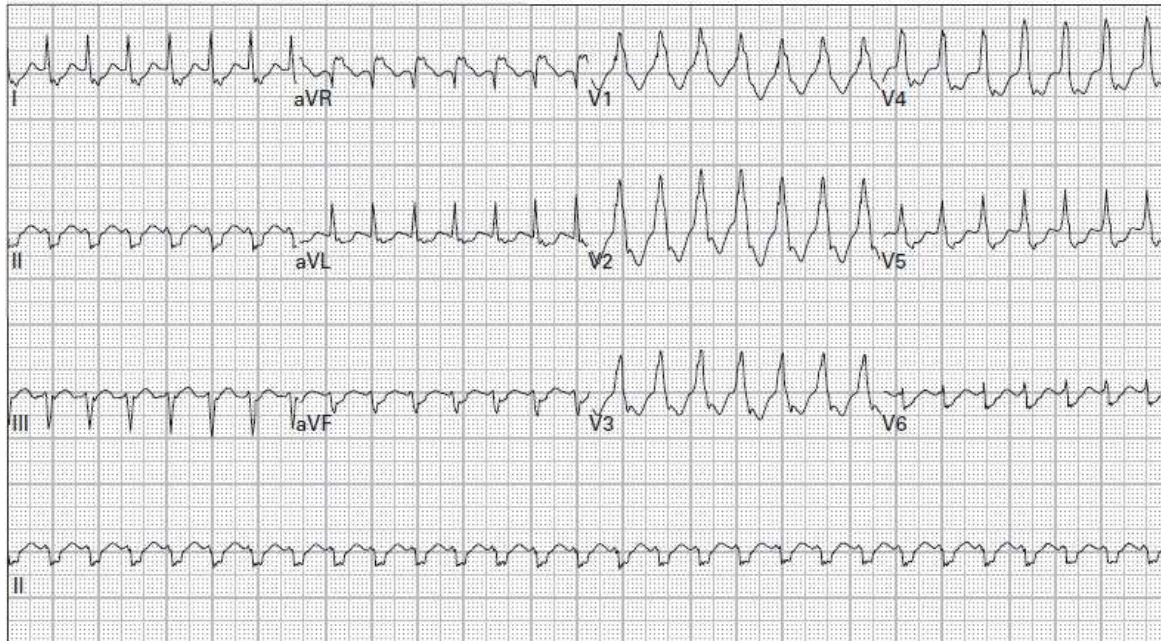

39. 74 year old man with chest pain and palpitations



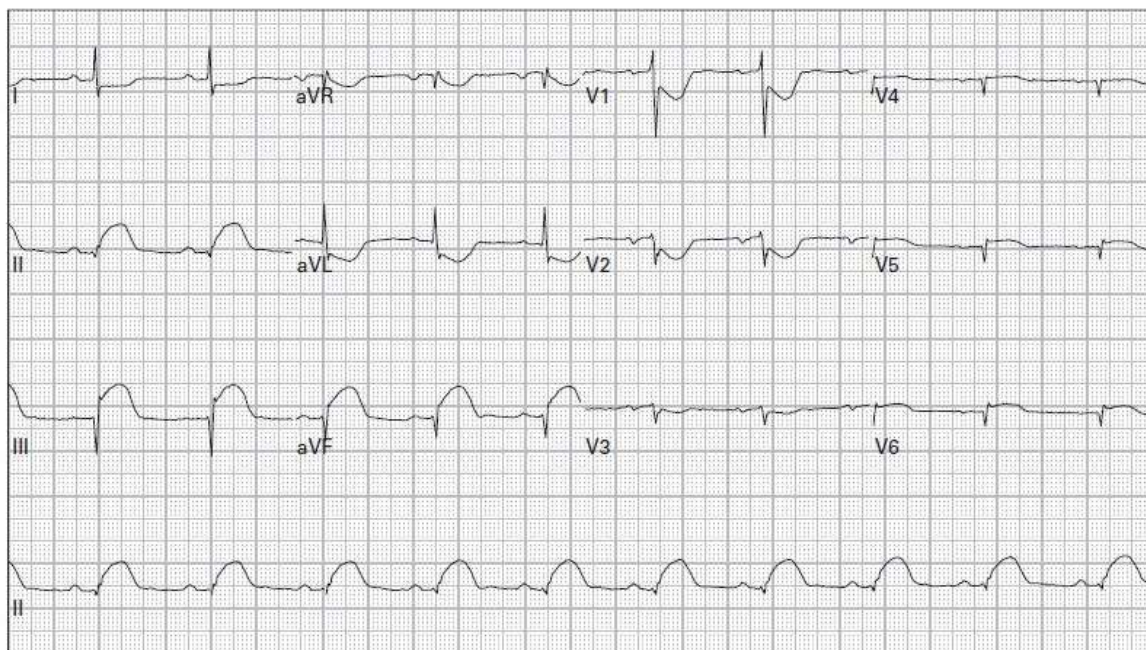

31. 57 year old man with chest pressure and diaphoresis (right-sided precordial leads)



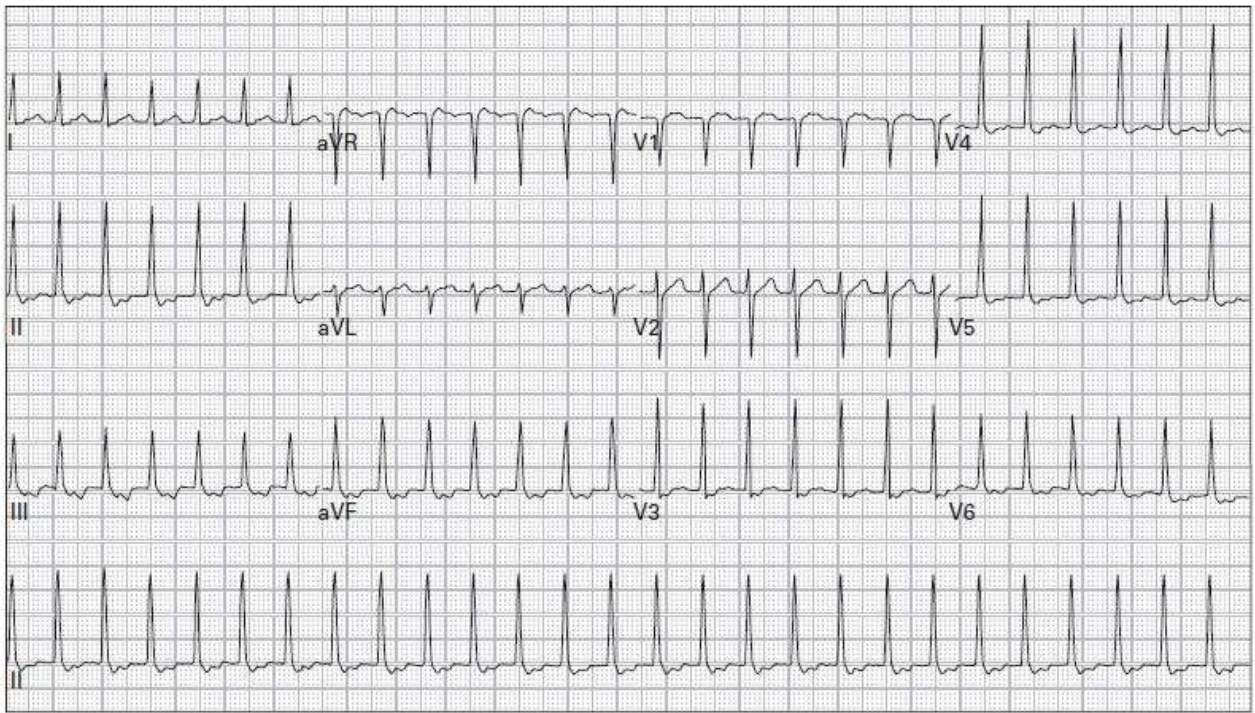

27. 40 year old woman with palpitations and lightheadedness



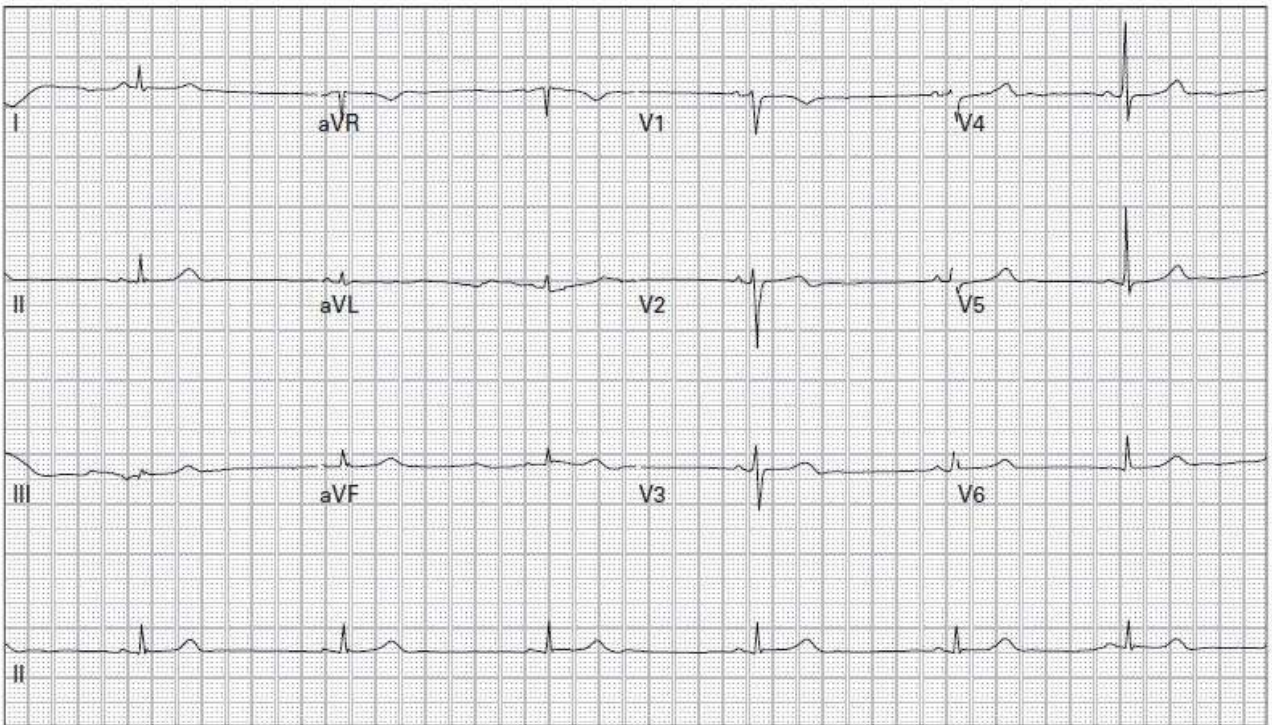

54. 48 year old woman presents after a clonidine overdose



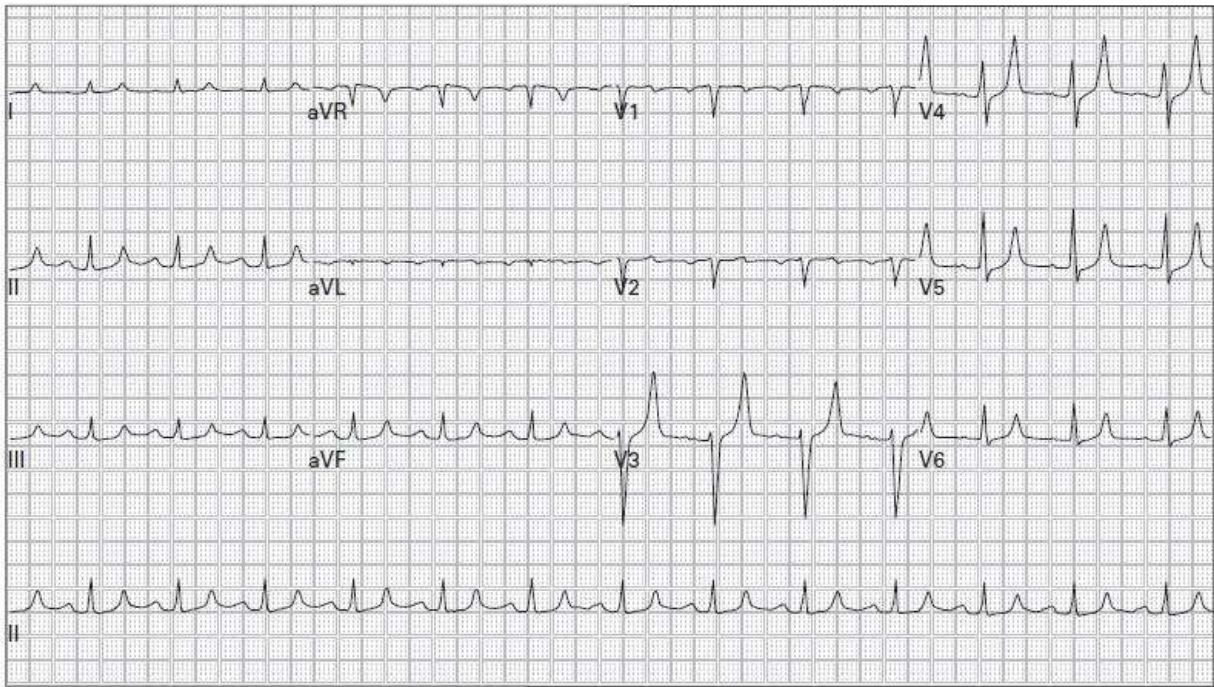

52. 62 year old man with renal failure complains of progressive dyspnea and orthopnea after missing his last two hemodialysis sessions

Diagnosis	Score	students' score
	4	
	4	
	4	
	4	
Total score	20	