Supplementary figure.1 CT scans showed the EVA in both ears in III-1.(A) the original image of Figure.1C . (B) the original image of Figure.1D.

A

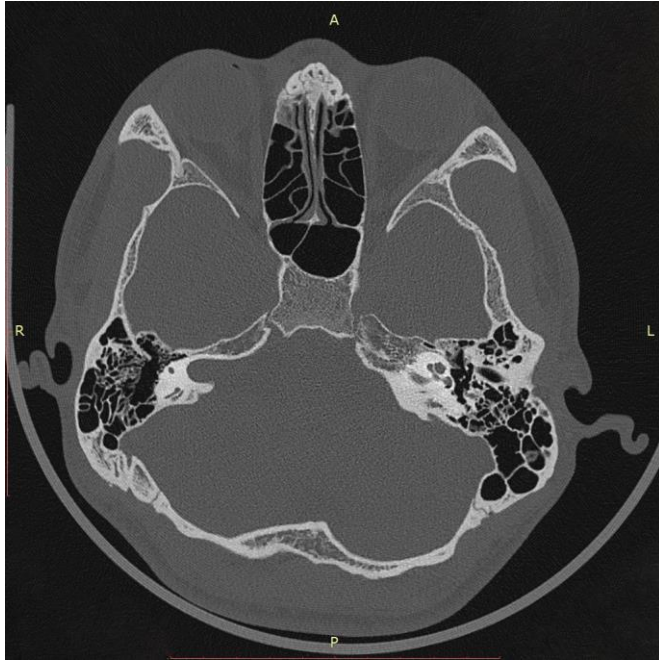

B

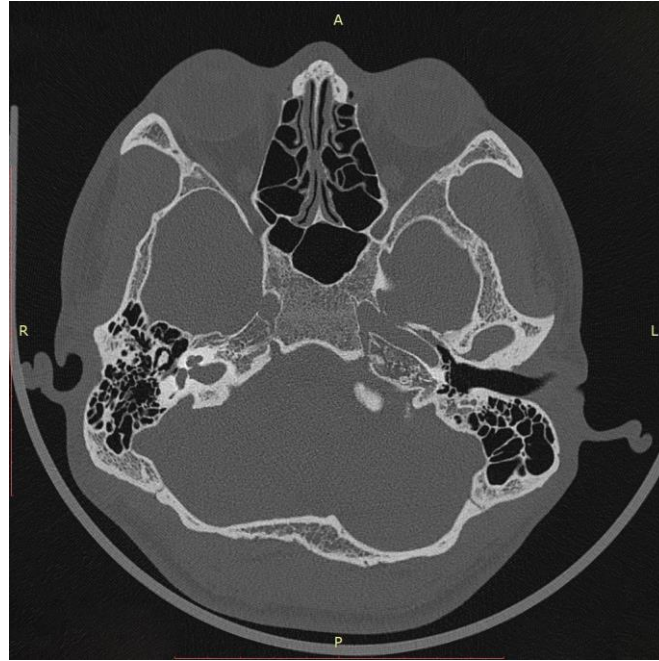

Supplementary figure.2 MRI scans showed the lymphatic enlargement in both ears in III-1.(A) the original image of Figure.1E . (B) the original image of Figure.1F.

A

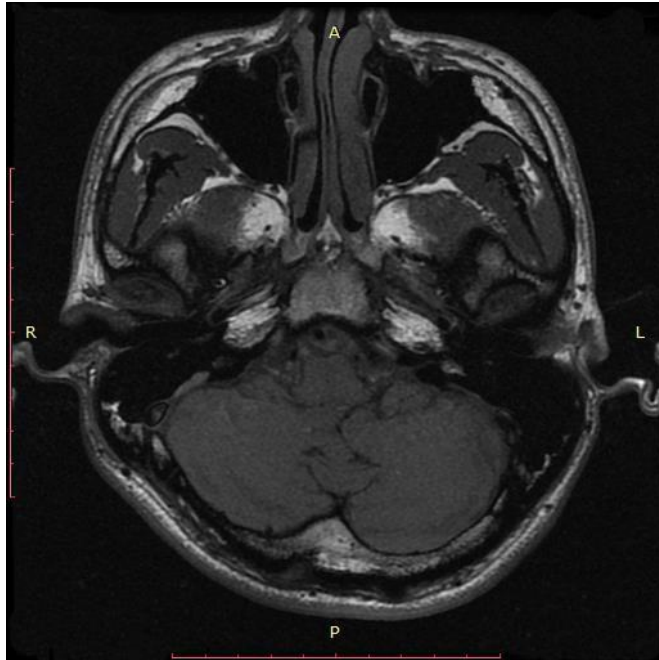

B



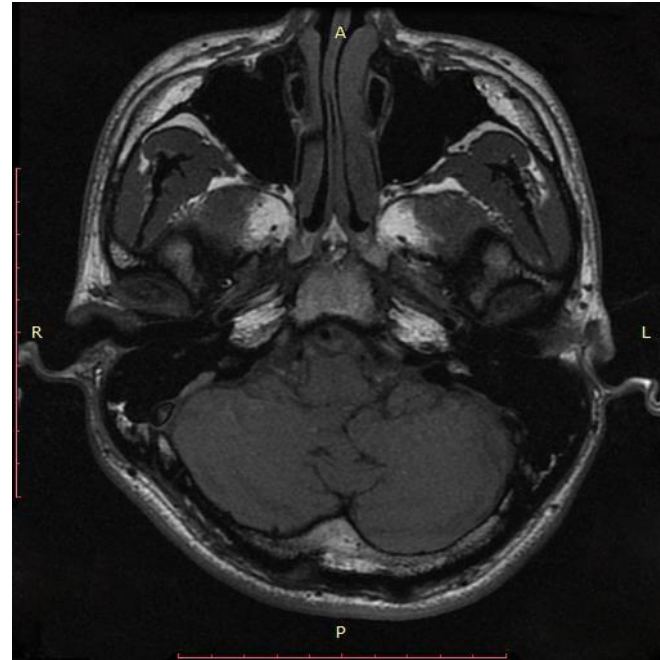

Supplementary figure.3 CT scans showed the EVA in both ears in III-2.(A) the original image of Figure.1G. (B) the original image of Figure.1H.

A

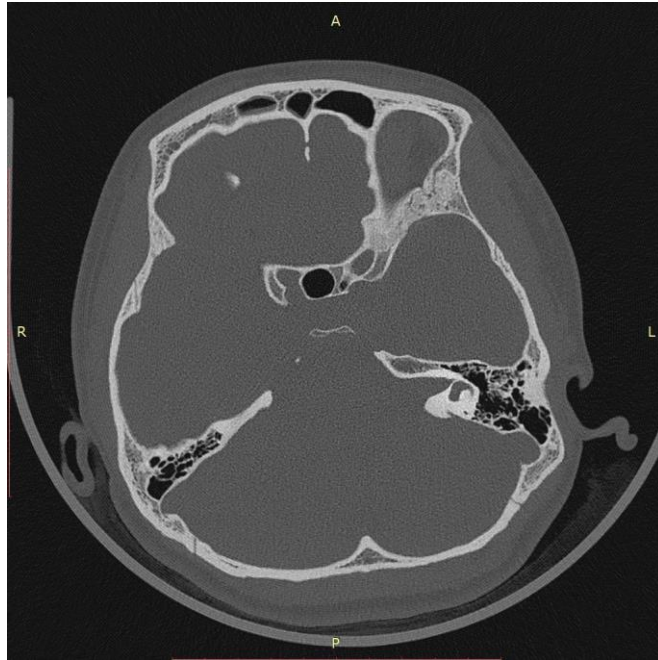

B



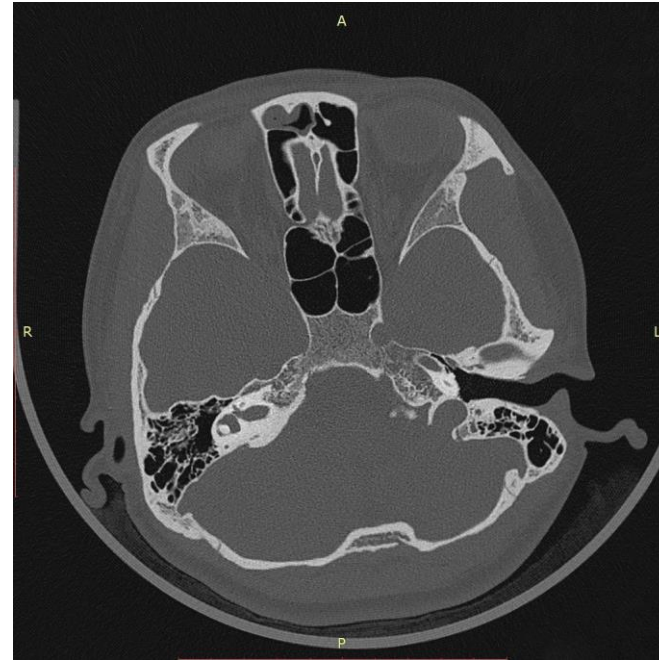

Supplementary figure.4 The original ,unprocessed versions of figure.5B. (A) the original blot of ACTIN. (B) the original blot of SLC26A4.

A



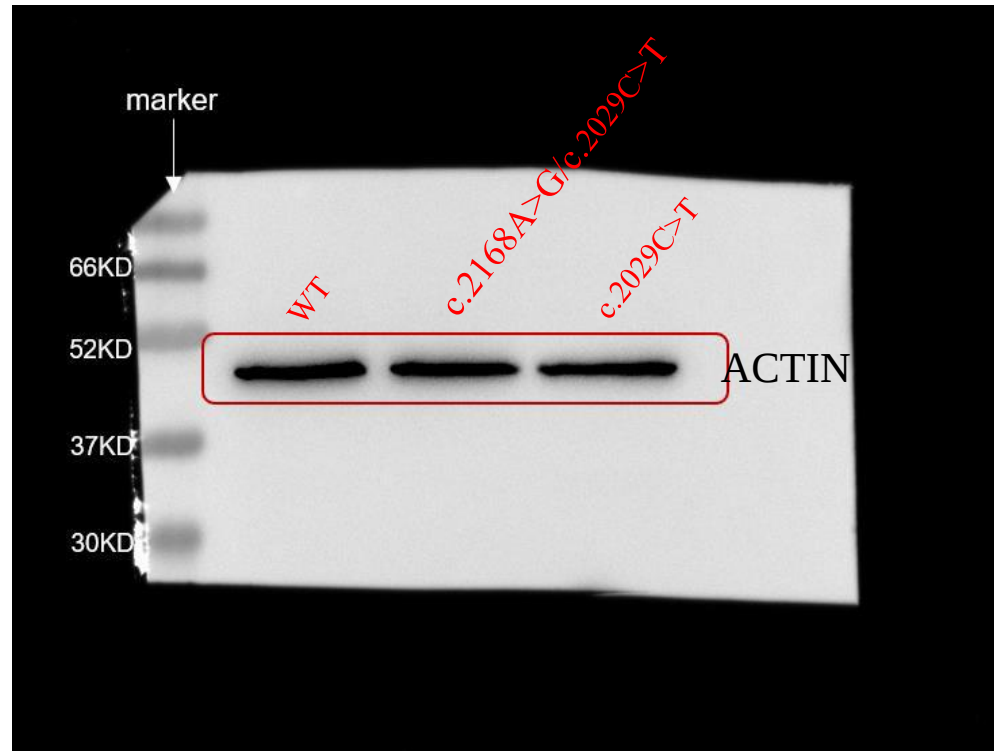

B

