Central slice of radical prostatectomy



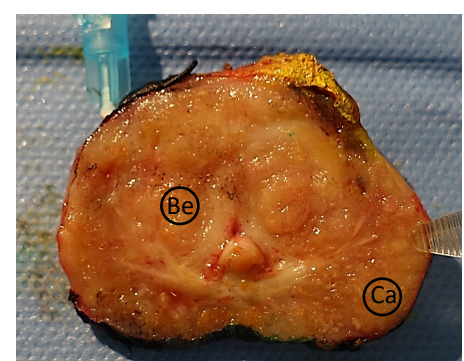

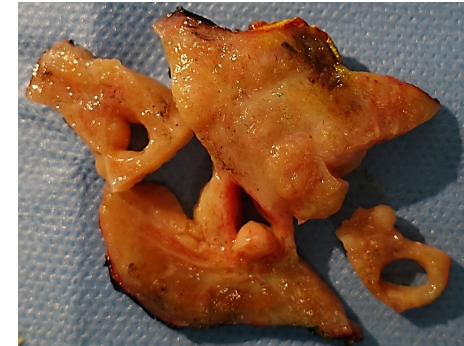

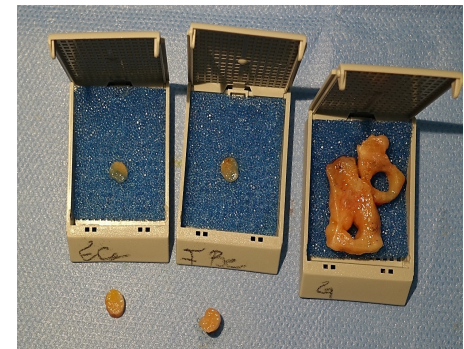

Paired benign (TZ left) and cancer (PZ right) punch biopsies plus surrounding tissue and biopsy tops for validation



HE histological and IHC double staining (p63/AMACR) validation of biopsy top and surrounding tissue



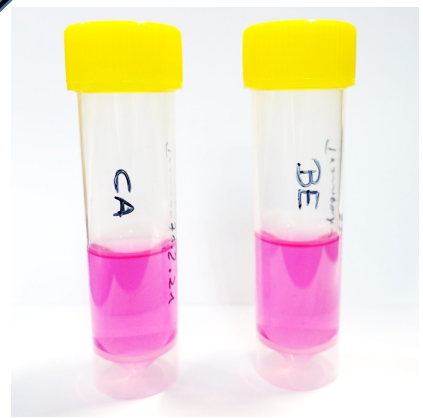

Biopsies in transport medium for tissue digestion for NEC/TEC cultures or scRNA-seq



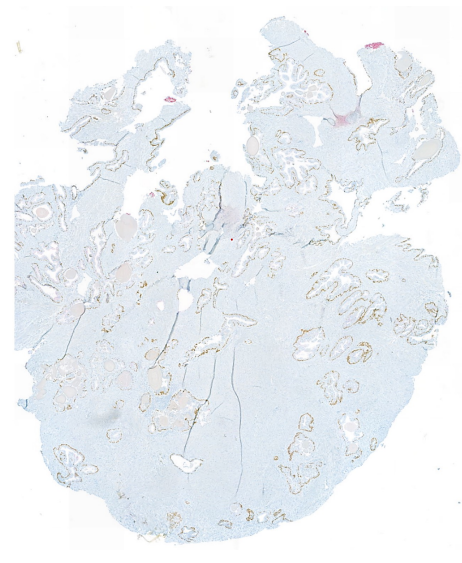

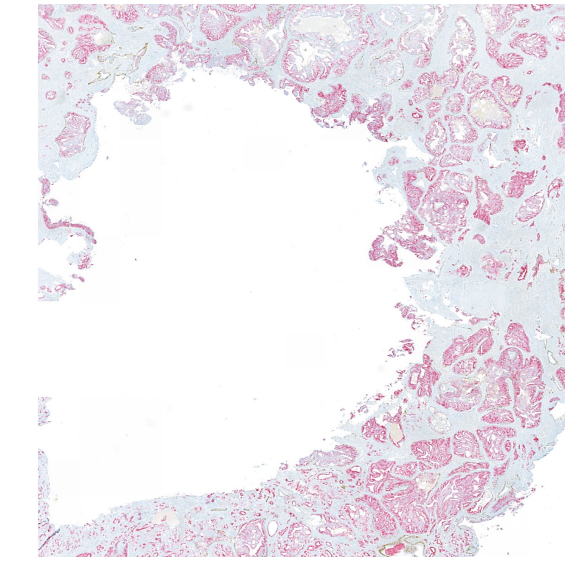

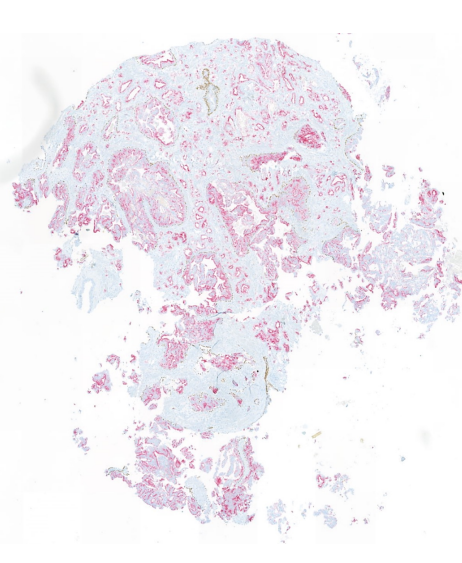

20x magnification of IHC double staining (p63/AMACR) of biopsy top and surrounding tissue (upper - Benign: AMACR-/p63+, lower - Cancer: AMACR+/p63-)