Additional file 4: Histopathological results of liver, stomach and duodenum after a five-week AEE treatment (HE $\times$ 100).



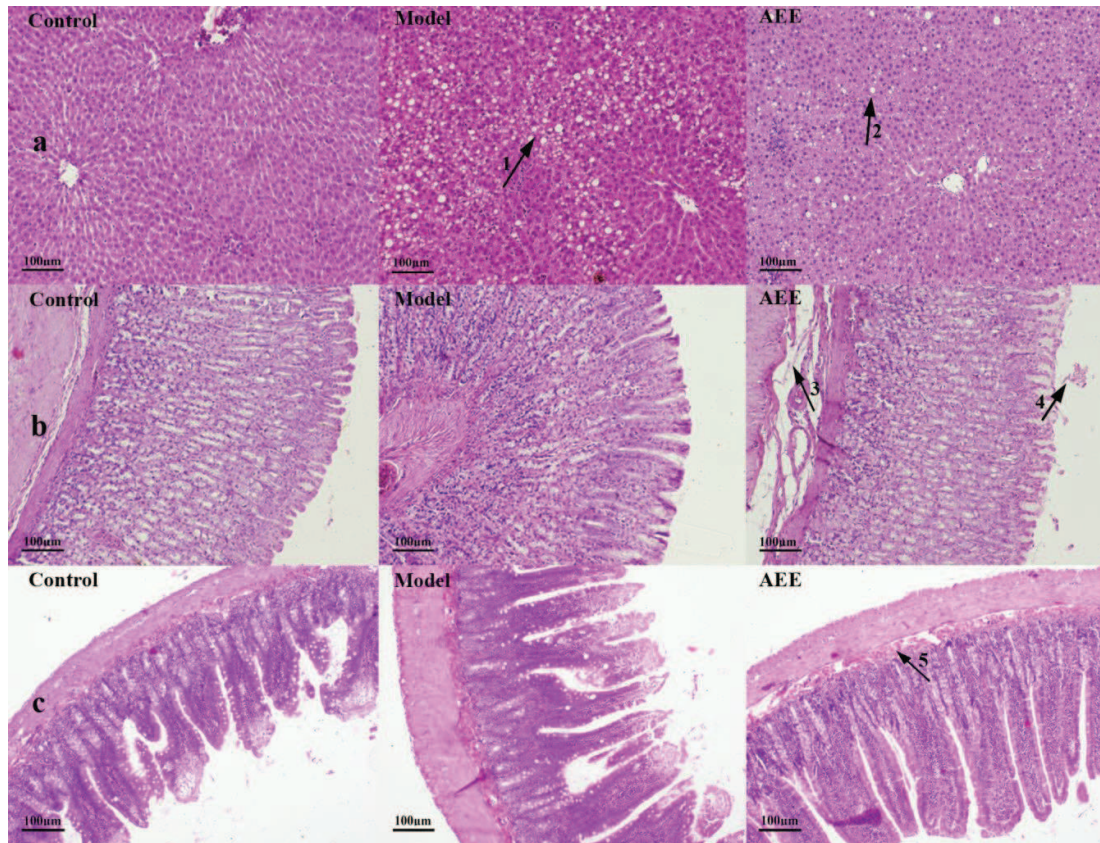

a: liver tissue; b: stomach; c: duodenum. In comparison with the model group, fatty degenerations and fat droplets of liver cells in AEE were significantly decreased (arrow 1-2). Minor pathological changes including hyperemia, edema and ecclasis were found (arrow 3-5).