HFHS+PBS



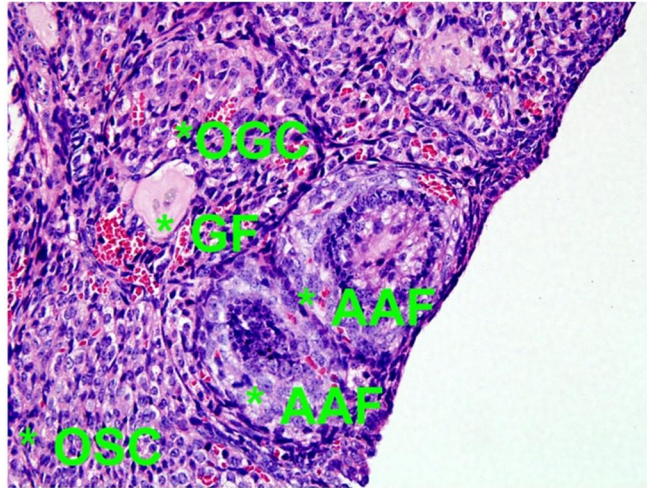

HFHS+ES



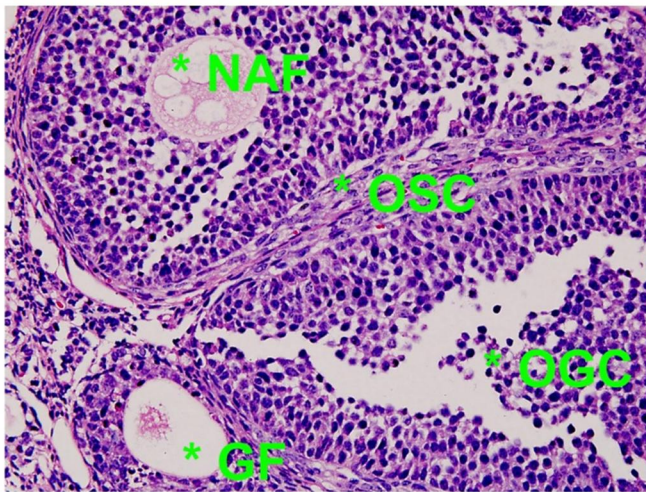

HFHS+Untreated

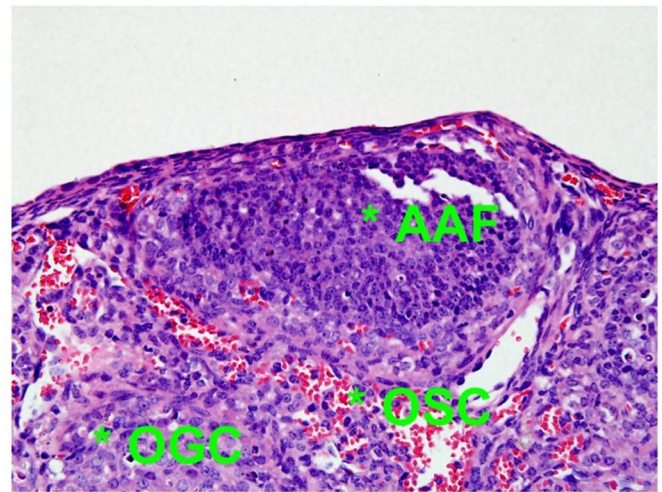

Figure S3. Pathological examination results of H&E staining in ovarian tissues of each group

* NAF: Normal antral follicles; * GF: Growing follicles; * PF: Primordial follicles; * OGC: Ovarian granulosa cells; * CL: Corpus luteum; * AAF: Abnormal atretic follicles; * OSC: Ovarian stromal cells;

Magnification = 400×.