Humeral head (size-corrected)

scDA



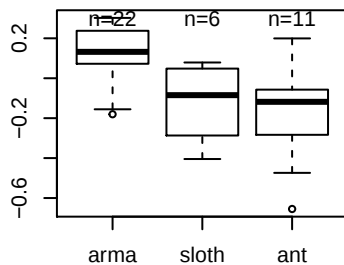

scConn.D



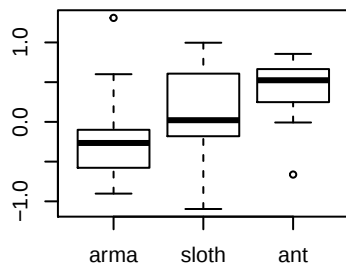

BV/TV



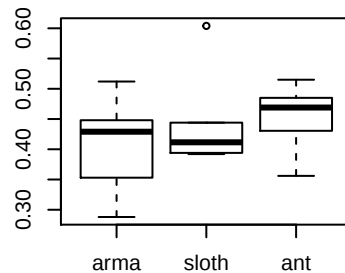

scBS/TV



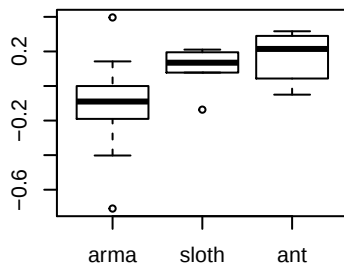

scTb.Th Mean



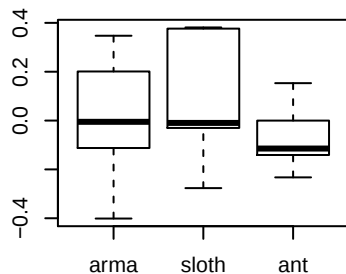

scTb.Sp Mean

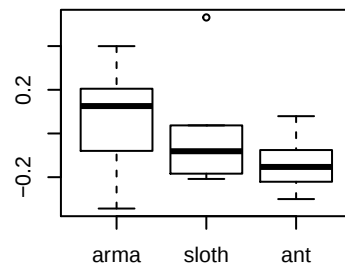

scAverage branch length

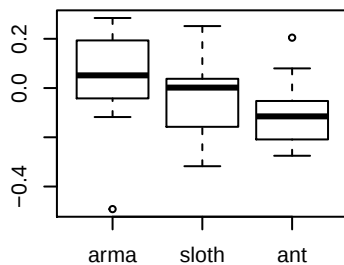

Humeral capitulum (size-corrected)

scDA



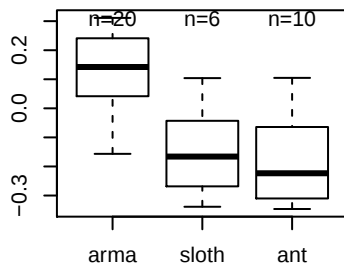

scConn.D



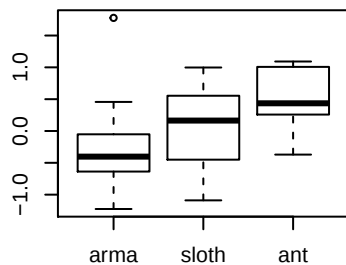

BV/TV



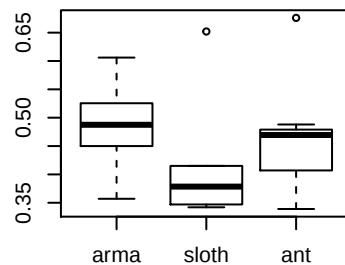

scBS/TV



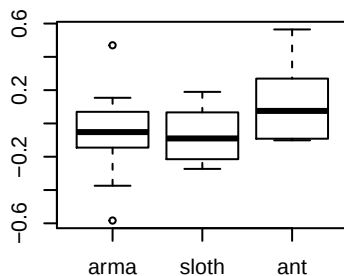

scTb.Th Mean



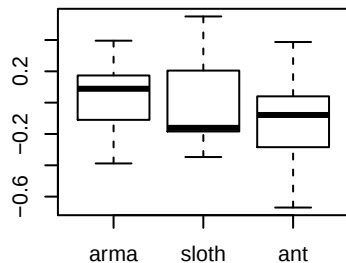

scTb.Sp Mean

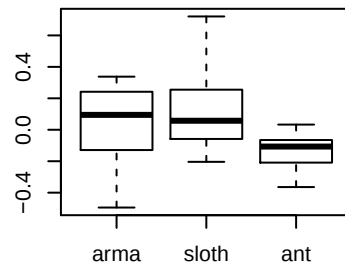

scAverage branch length

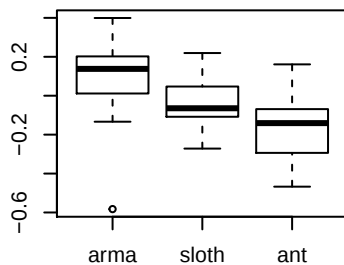

Radial head (size-corrected)

scDA



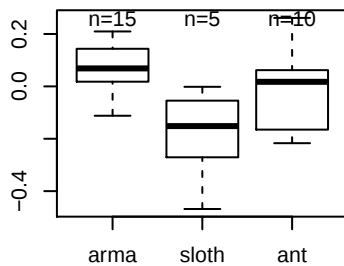

Conn.D



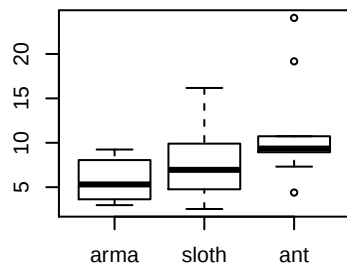

scBV/TV



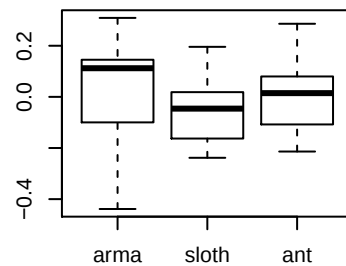

scBS/TV



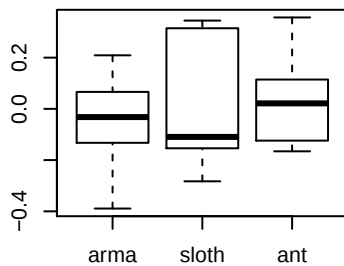

Tb.Th Mean



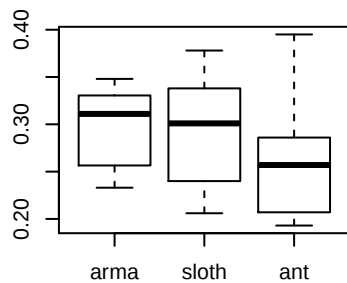

Tb.Sp Mean

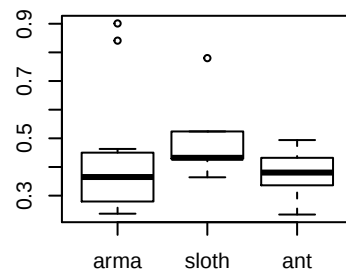

Average branch length

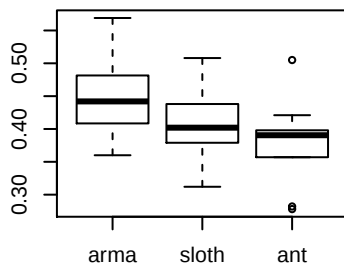

Radial trochlea (size-corrected)

scDA



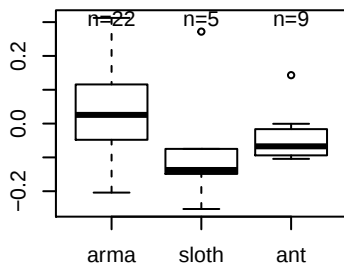

scConn.D



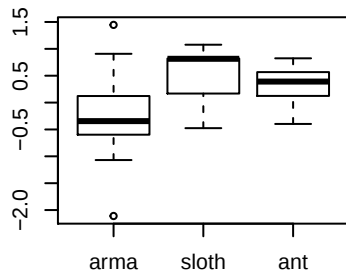

BV/TV



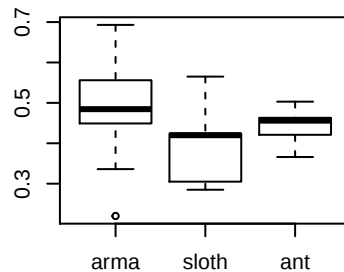

scBS/TV



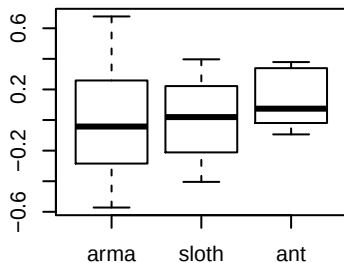

scTb.Th Mean



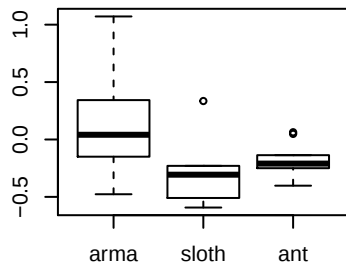

scTb.Sp Mean



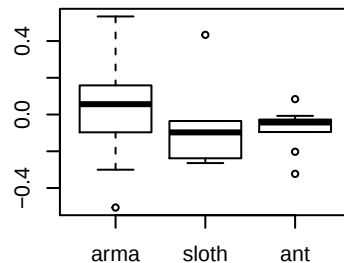

scAverage branch length

