## Fiducial markers



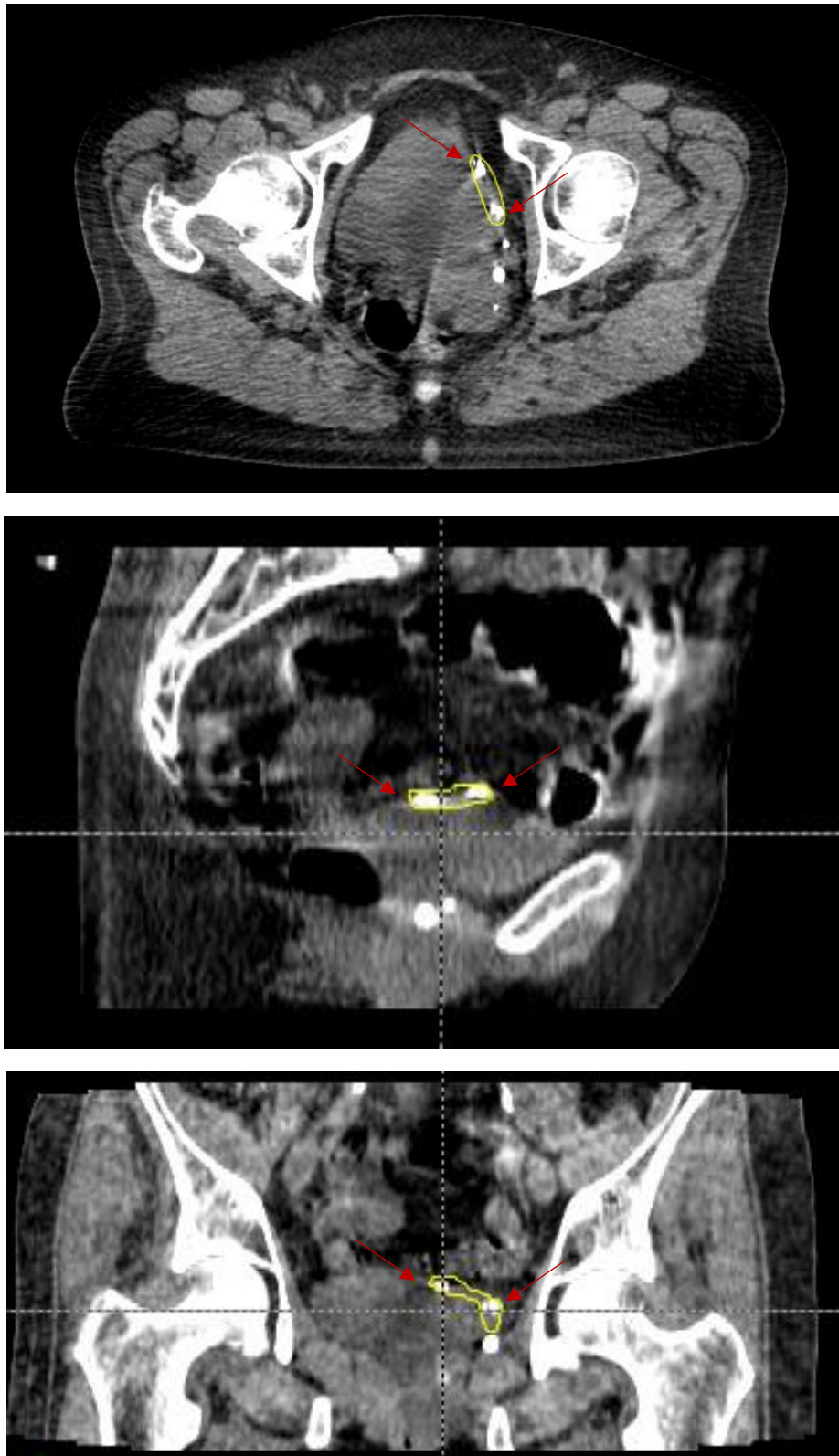

*Additional file 8 : Representation of a GTV delineation (yellow) on an online CBCT (from up to down: axial, sagittal and coronal). Fiducial markers (white spots) indicated with red arrows are used as aid for the delineation.*