

Supplement Figure 1

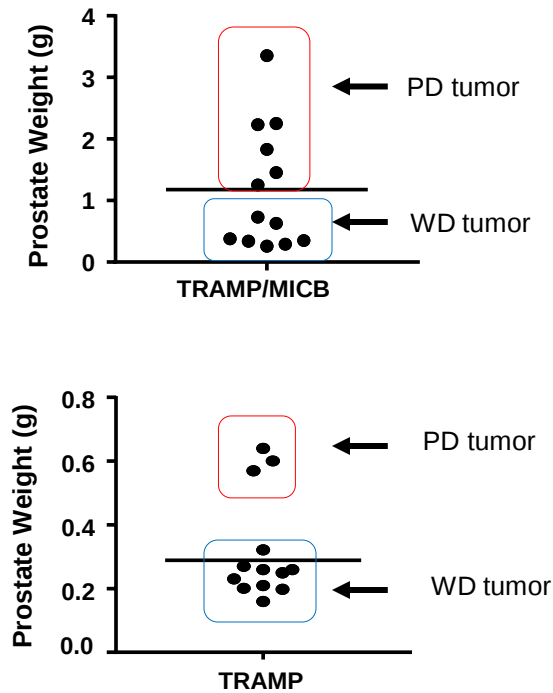

Figure S1. Prostate weight in TRAMP and TRAMP/MICB animals. Partial of this data has been published (references 13, 16, 17). The poorly-differentiated (PD) and well-differentiated (WD) tumor were defined according to pathology criteria. Generally, PD tumors are invasive tumors.