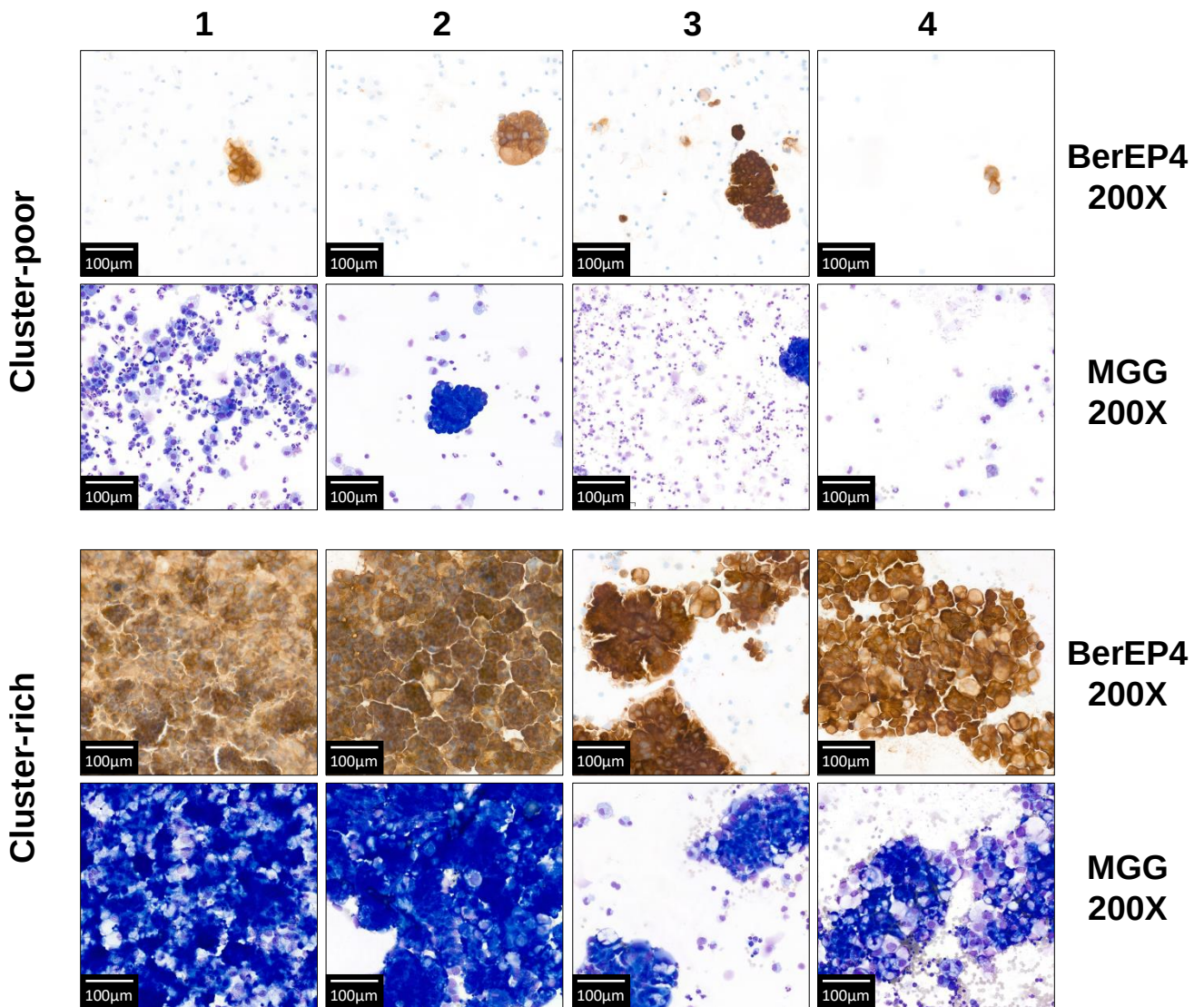




Supplementary Figure 1 - Morphological analysis of high grade serous ovarian carcinoma ascitis. High grade ovarian serous carcinoma immunohistochemistry taken from ascites fluid of 4 different cluster-poor and cluster-rich patients (x200 magnification). MGG = May-Grünwald-Giemsa.