

Radiologic complete response (rCR) in contrast-enhanced MRI after neoadjuvant chemotherapy for early or locally advanced breast cancer predicts recurrence-free survival but not pathologic complete response (pCR).

Supplementary material

Figure S1

	pCR	non-pCR
rCR	True positive (TP)	False positive (FP)
non-rCR	False nevasive (FN)	True negative (TN)

Figure S2

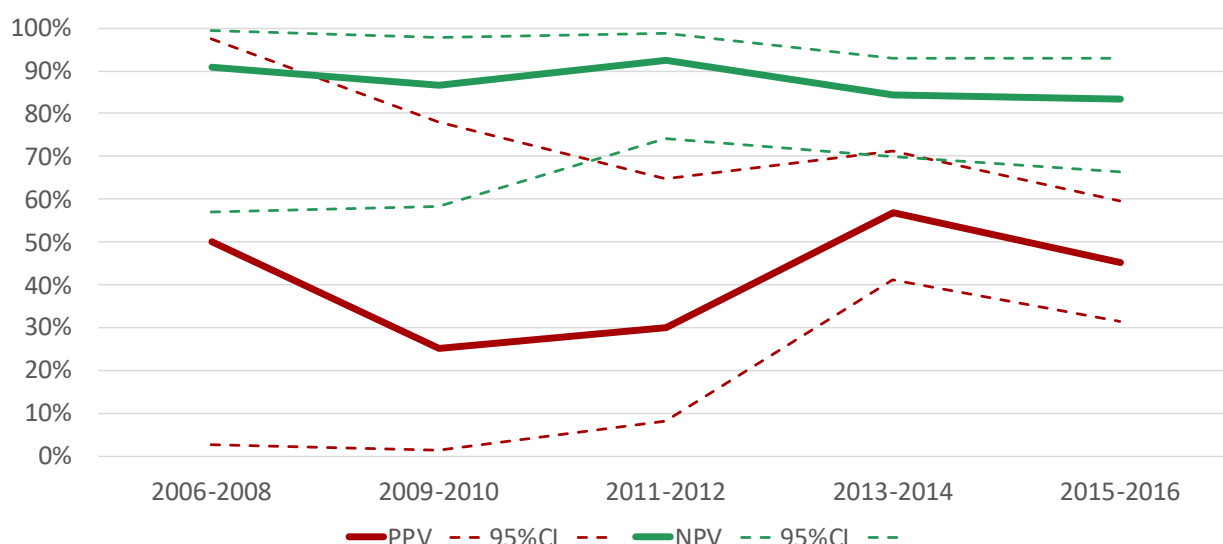

Figure S3

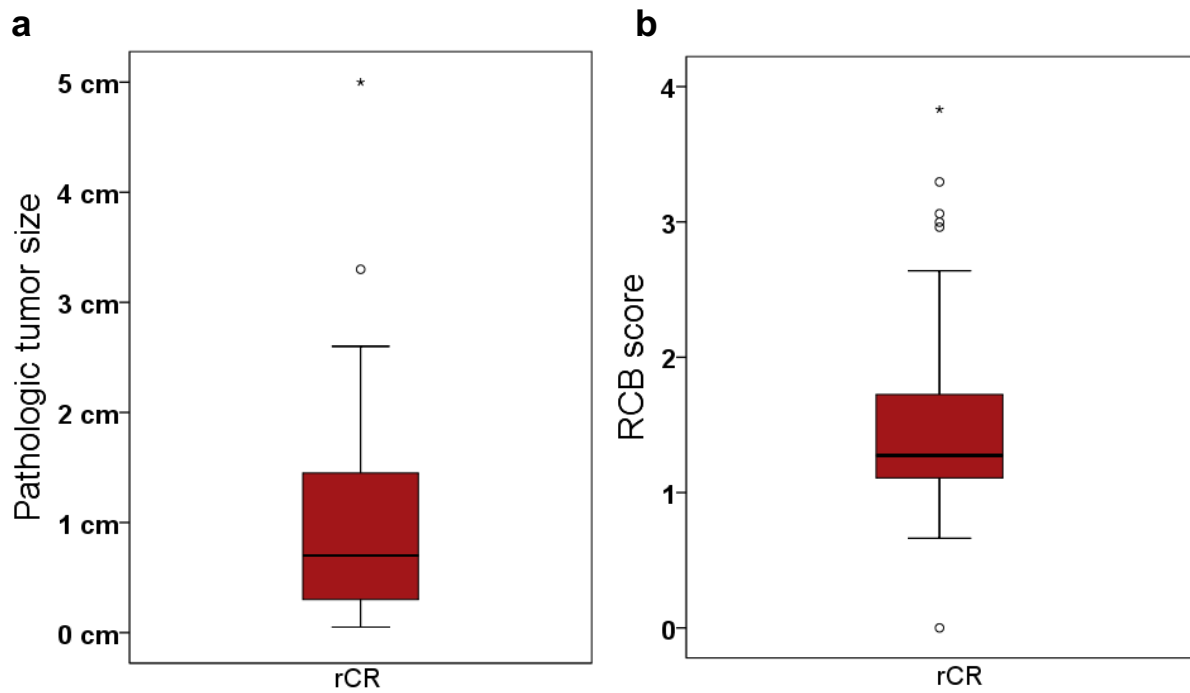

Figure S4

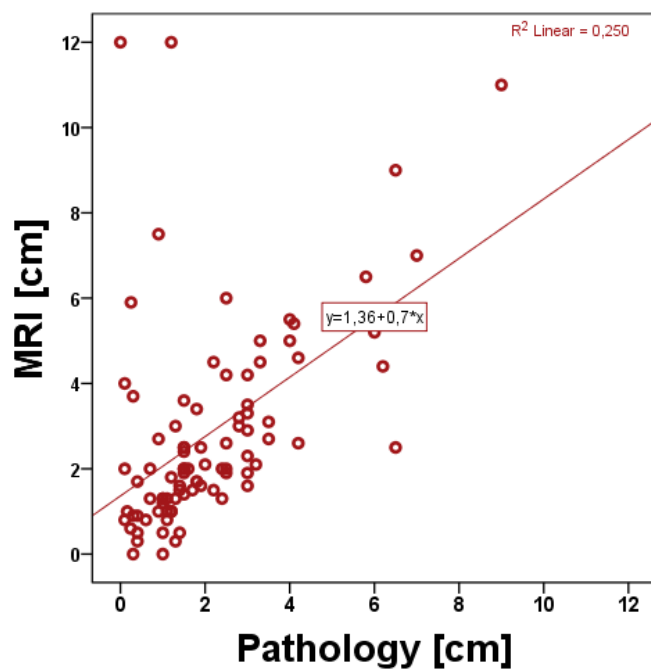

Figure S5



	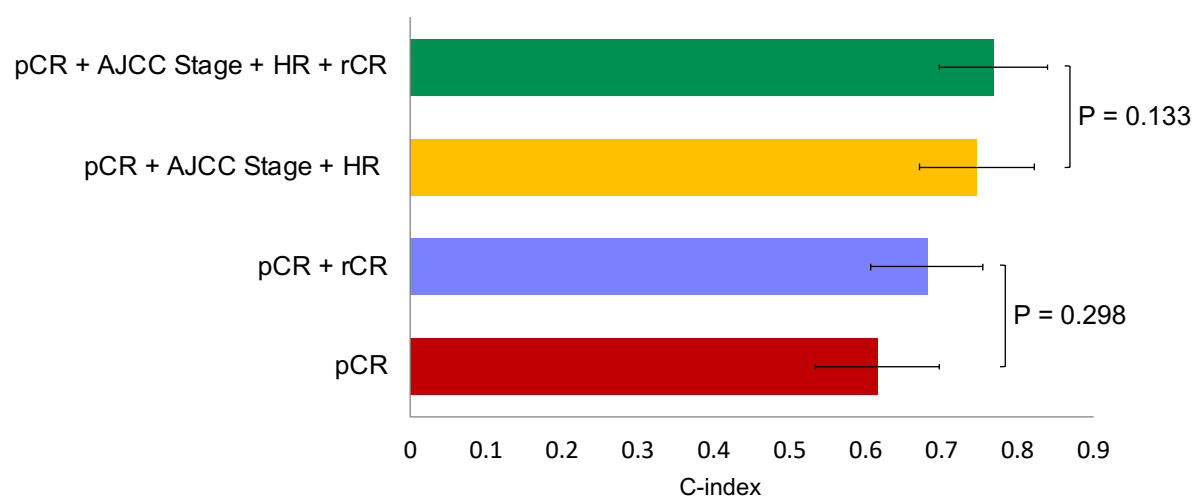 pCR (95%CI)	pCR + rCR	pCR + AJCC + HR	pCR + AJCC + HR + rCR
c-index	0.615	0.681	0.746	0.768
95%CI	0.533-0.696	0.607-0.754	0.670-0.822	0.696-0.840
10-fold cross validation	0.586	0.639	0.699	0.749

Figure S6

