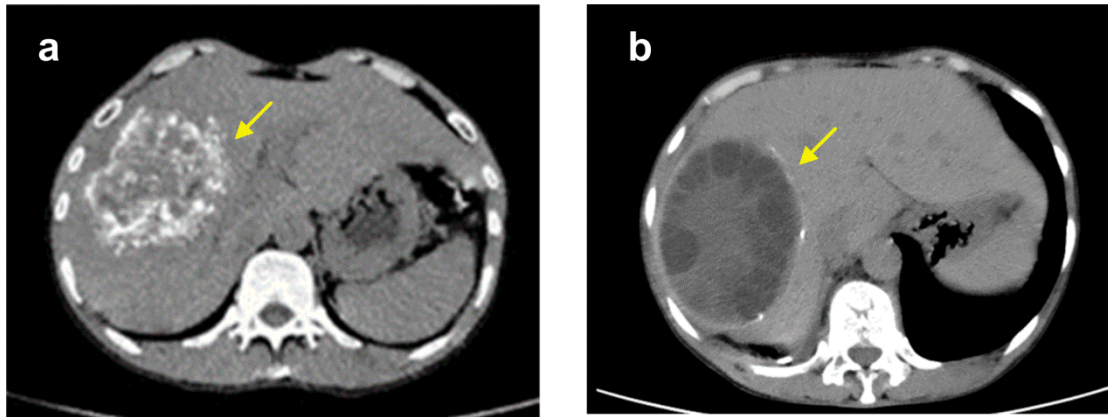




Additional file 1. Figure S1. Typical abdominal CT images of echinococcosis lesions in patients. Echinococcosis lesions are indicated by arrowheads, (a) hepatic alveolar echinococcosis, CT image reveals dense calcification with irregular and indistinct margins in the lesion; (b) hepatic cystic echinococcosis, CT image shows a sharply defined homogeneous cyst with multiple daughter cyst.