

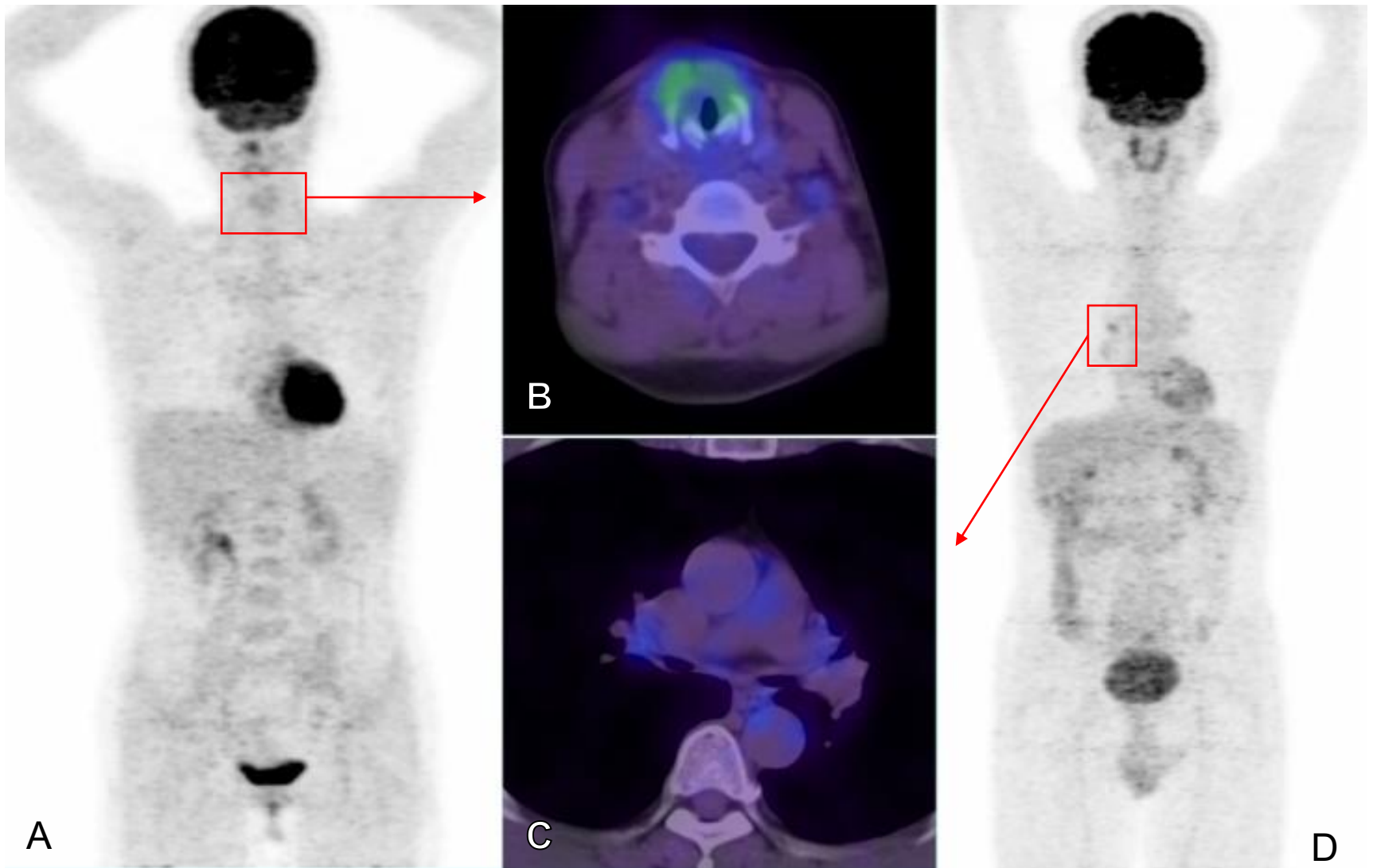


Fig.S3 Two patients in focal pattern. (A,B) showed only laryngeal involvement; (C,D) showed bilateral lobar-segmental involvement.

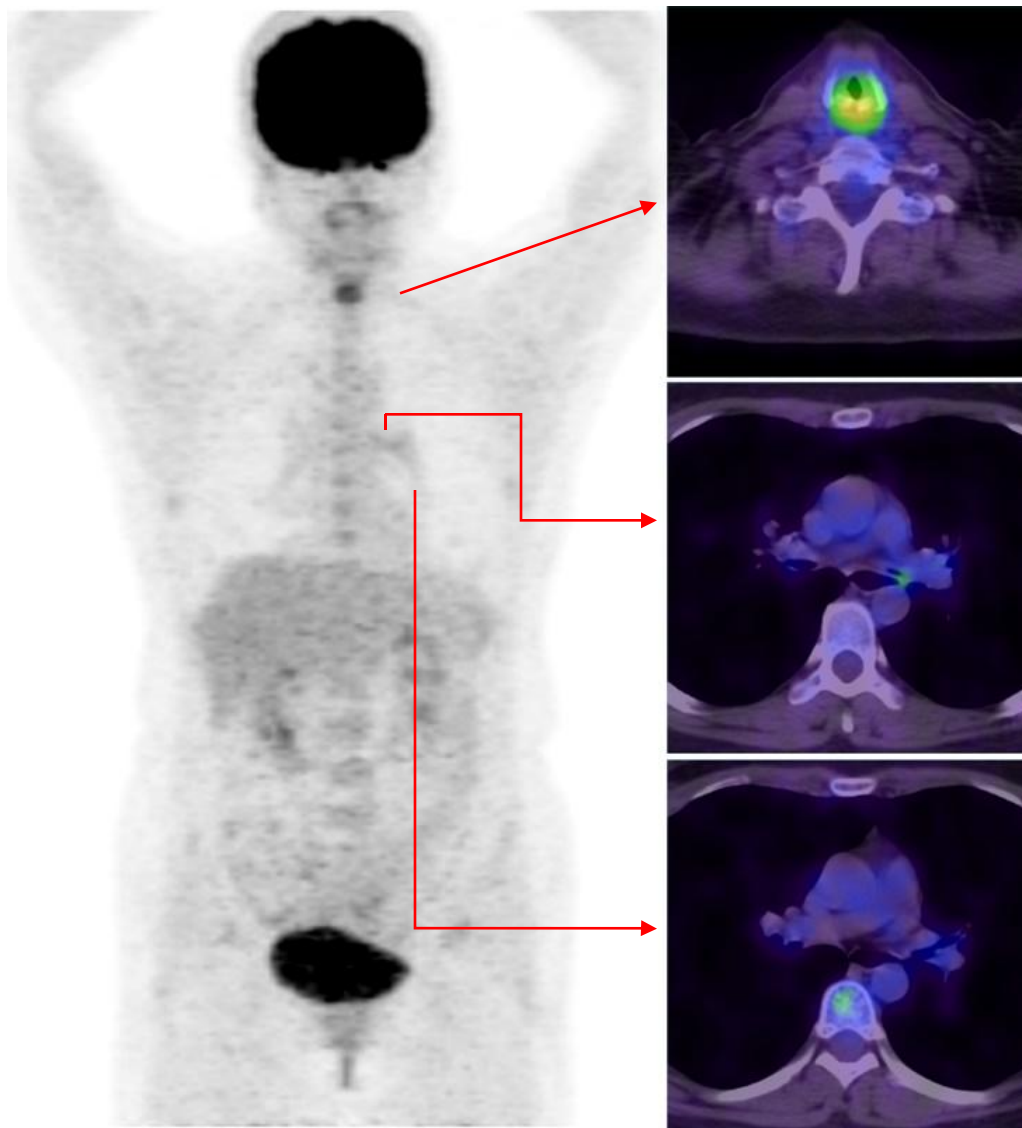

Fig. S4 Patient with multifocal pattern. Larynx, bilateral main bronchus and bilateral lobar-segmental involvement were demonstrated.

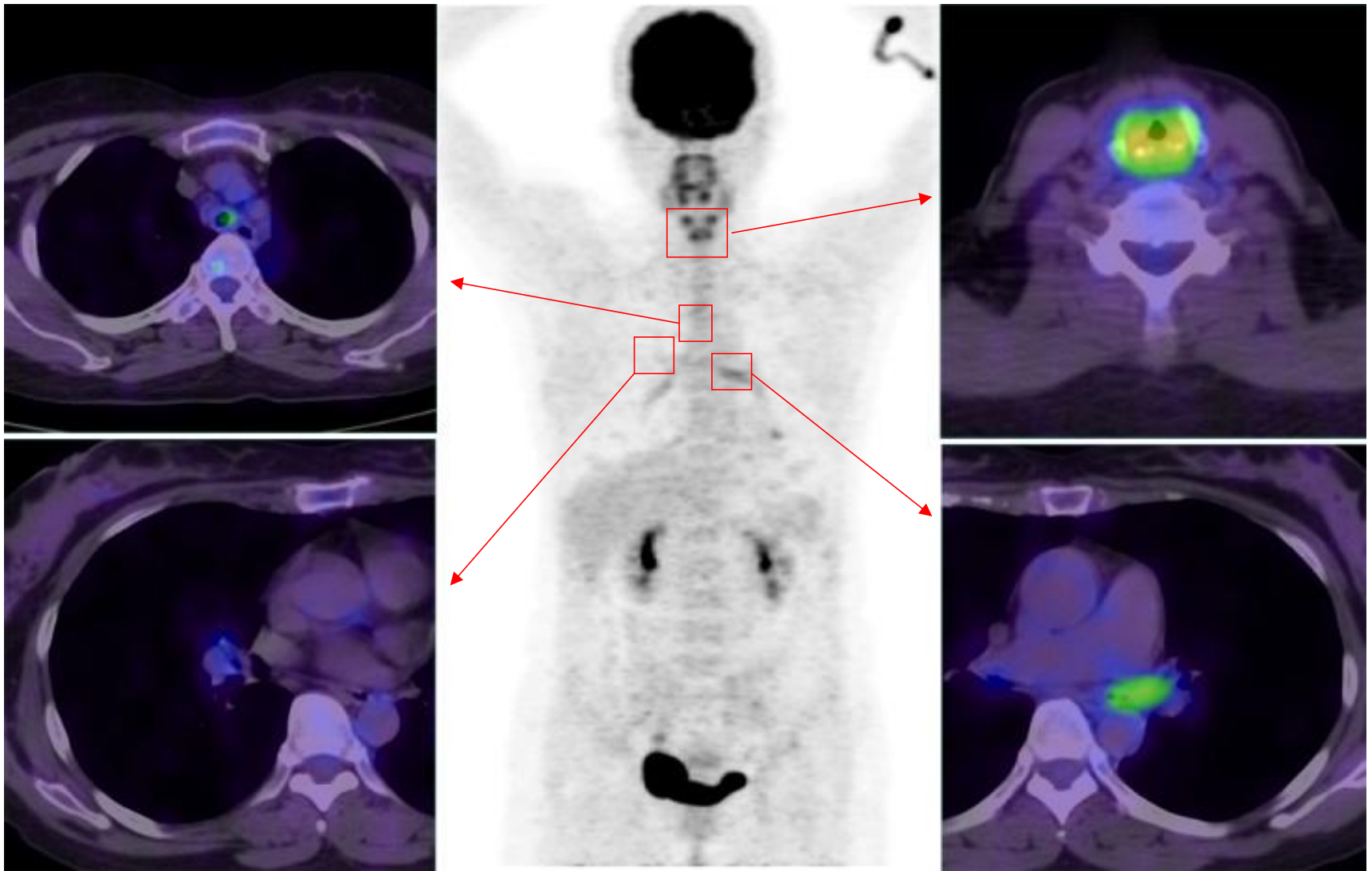

Fig. S5 One patient with diffuse pattern. All four segments of the laryngo-trachea-bronchial tree were involved.