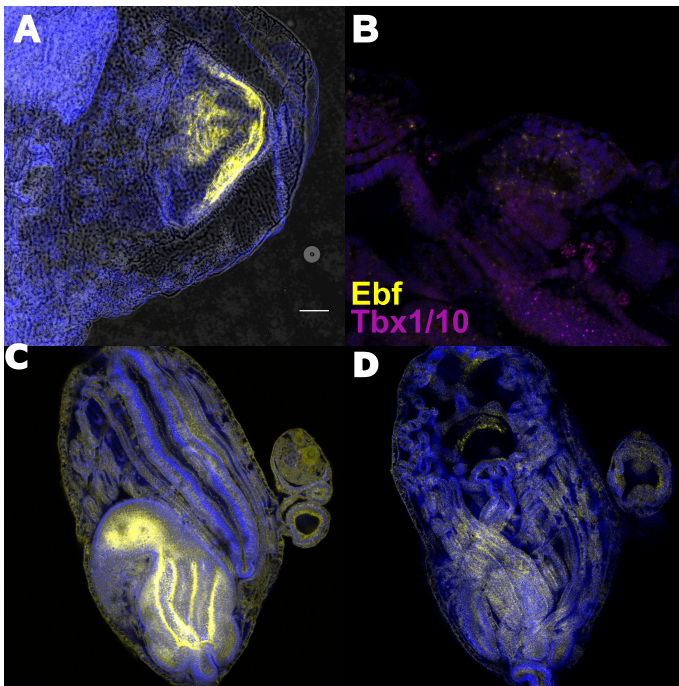




Supp. Fig. 16. Examples of background. The most recurring background is found in forming tunic in the (A) oral and atrial siphon. (B) TRITC coloration stains a specific cell type in the vasculature. (C-D) The detunicated objects show staining in the gut, the gonads. Hoechst (blue).