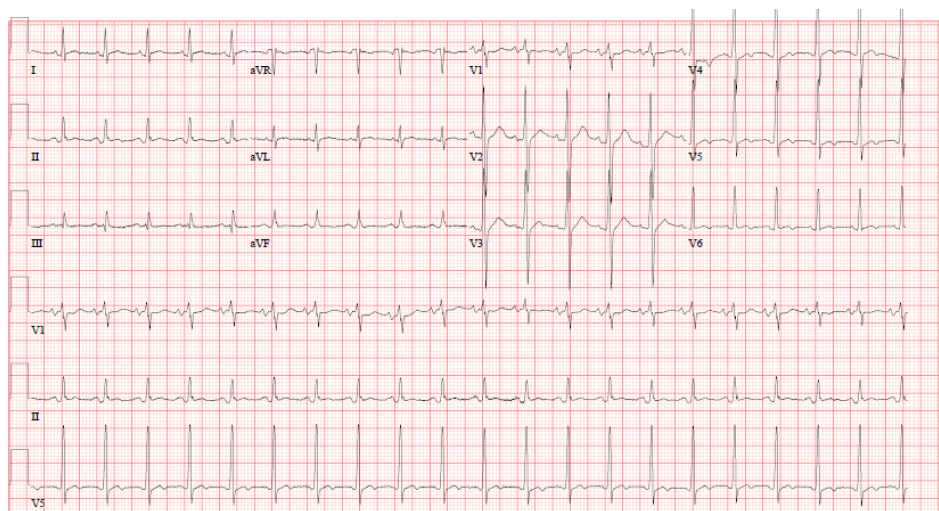




Supplemental figure . EKG was obtained during chest pain. Diffuse PR segment depression can be appreciated. The patient was treated with colchicine for myopericarditis with progressive improvement.