

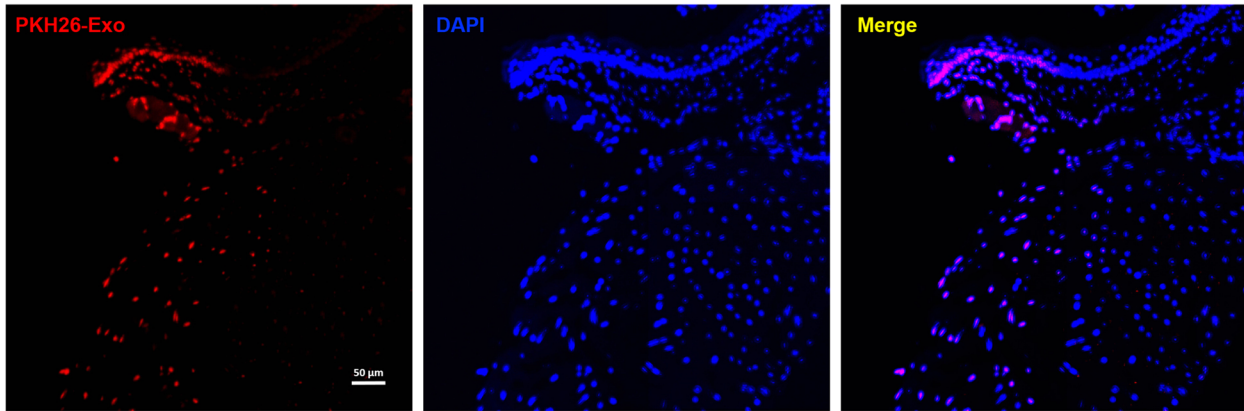


Fig. S3 Fate of SCAP-Exo in vivo. The in vivo tracking experiment showed that PKH-26-labelled SCAP-Exo were present in palatal gingival defects at 7 day post wounding. Scale bar = 50 μm.