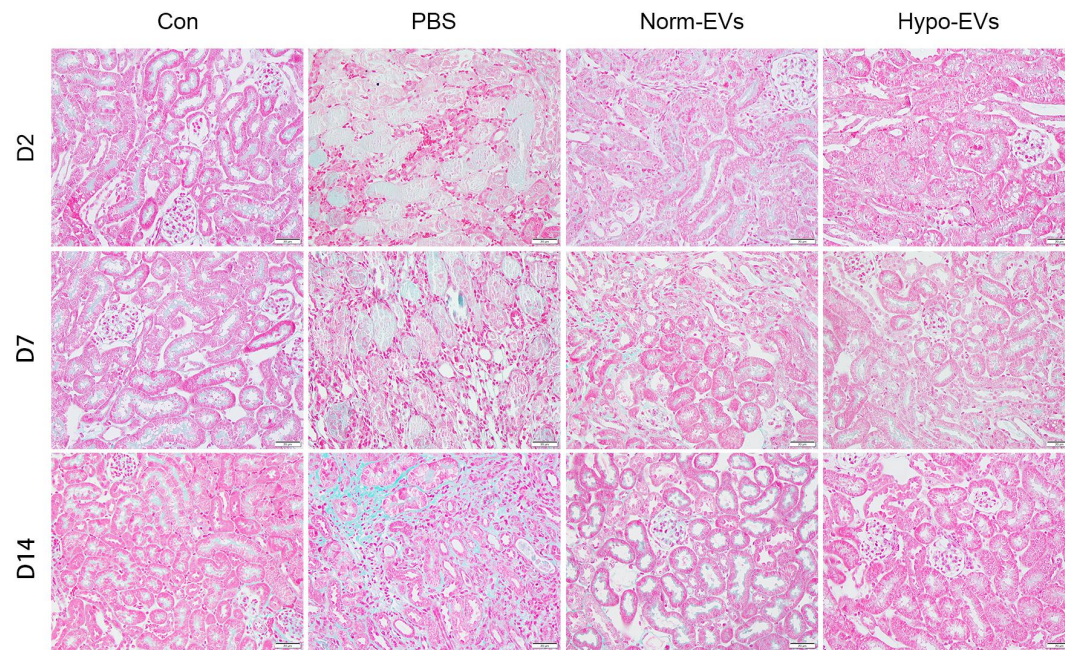




Additional file 1 Renal interstitial fibrosis development after I/R injure

Representative images of Masson trichrome staining in kidney at D2, D7 and D14 after I/R injure. Scale bar represents 50 μ m.