Patient #1

(Described elsewhere in detail: Mantyh WG, Spina S, Lee A, Iaccarino L, Soleimani-Meigooni D, Tsoy E, Mellinger TJ, Grant H, Vandevrede L, La Joie R, Lesman-Segev O, Gaus S, Possin KL, Grinberg LT, Miller BL, Seeley WW, Rabinovici GD. Tau Positron Emission Tomographic Findings in a Former US Football Player With Pathologically Confirmed Chronic Traumatic Encephalopathy. *JAMA Neurol*. 2020 Apr 1;77(4):517-521. doi: 10.1001/jamaneurol.2019.4509. PMID: 31904765; PMCID: PMC6990867.)

FDG-PET



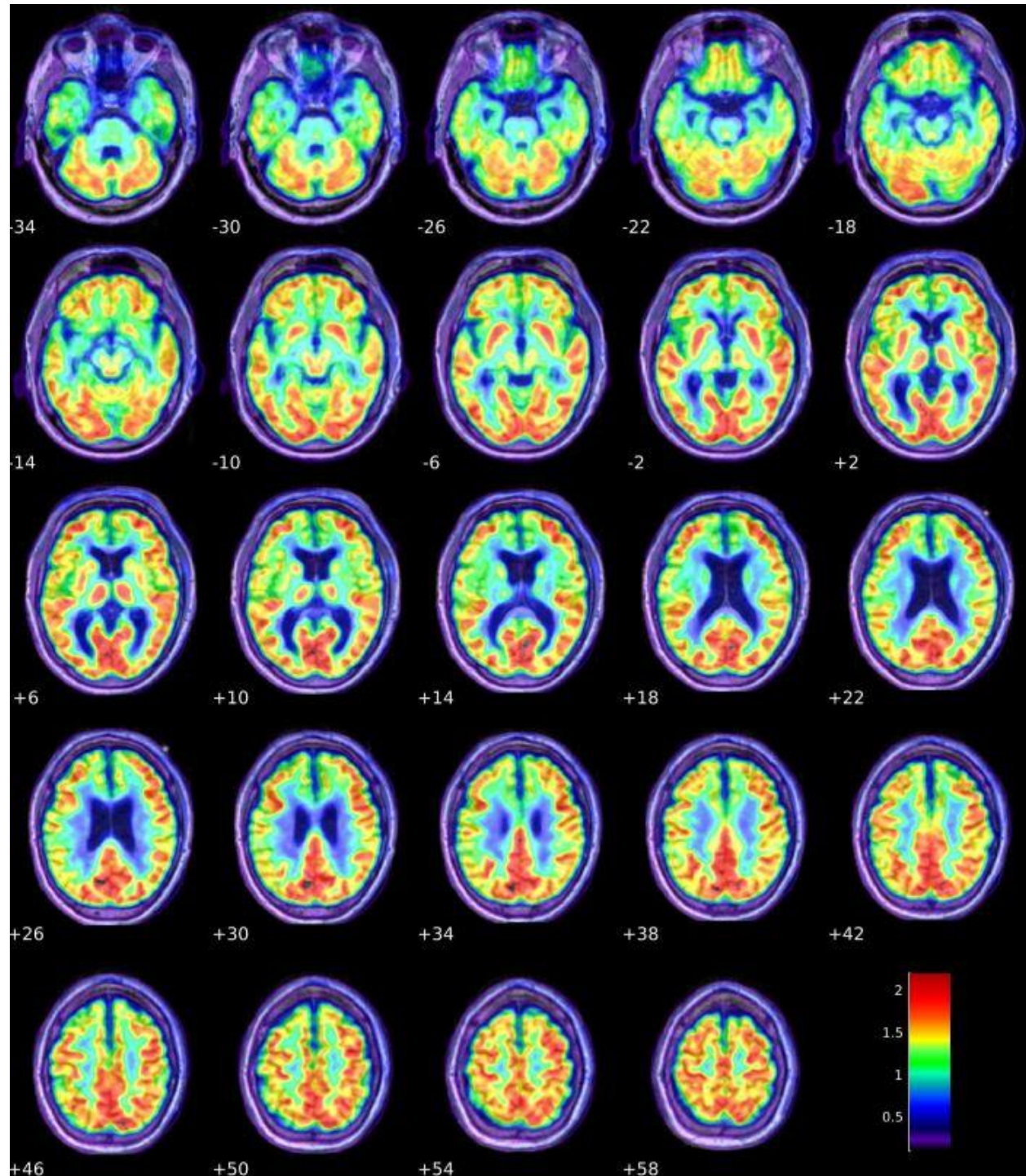

Patient #1

(Described elsewhere in detail: Mantyh WG, Spina S, Lee A, Iaccarino L, Soleimani-Meigooni D, Tsoy E, Mellinger TJ, Grant H, Vandevrede L, La Joie R, Lesman-Segev O, Gaus S, Possin KL, Grinberg LT, Miller BL, Seeley WW, Rabinovici GD. Tau Positron Emission Tomographic Findings in a Former US Football Player With Pathologically Confirmed Chronic Traumatic Encephalopathy. *JAMA Neurol*. 2020 Apr 1;77(4):517-521. doi: 10.1001/jamaneurol.2019.4509. PMID: 31904765; PMCID: PMC6990867.)

A β -PET (Pittsburgh compound B)



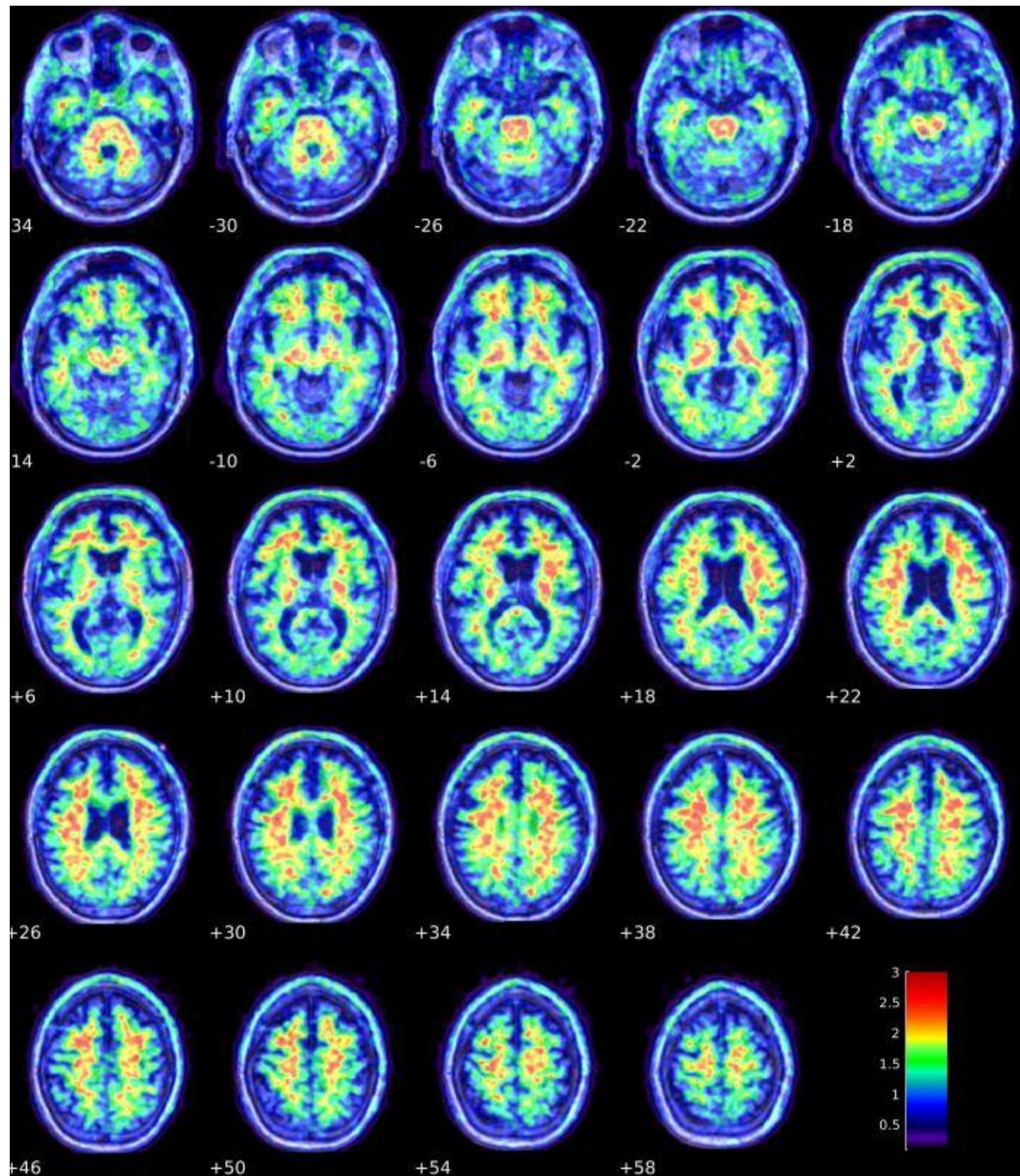

Patient #1

(Described elsewhere in detail: Mantyh WG, Spina S, Lee A, Iaccarino L, Soleimani-Meigooni D, Tsoy E, Mellinger TJ, Grant H, Vandevrede L, La Joie R, Lesman-Segev O, Gaus S, Possin KL, Grinberg LT, Miller BL, Seeley WW, Rabinovici GD. Tau Positron Emission Tomographic Findings in a Former US Football Player With Pathologically Confirmed Chronic Traumatic Encephalopathy. *JAMA Neurol*. 2020 Apr 1;77(4):517-521. doi: 10.1001/jamaneurol.2019.4509. PMID: 31904765; PMCID: PMC6990867.)

Tau-PET (Flortaucipir)



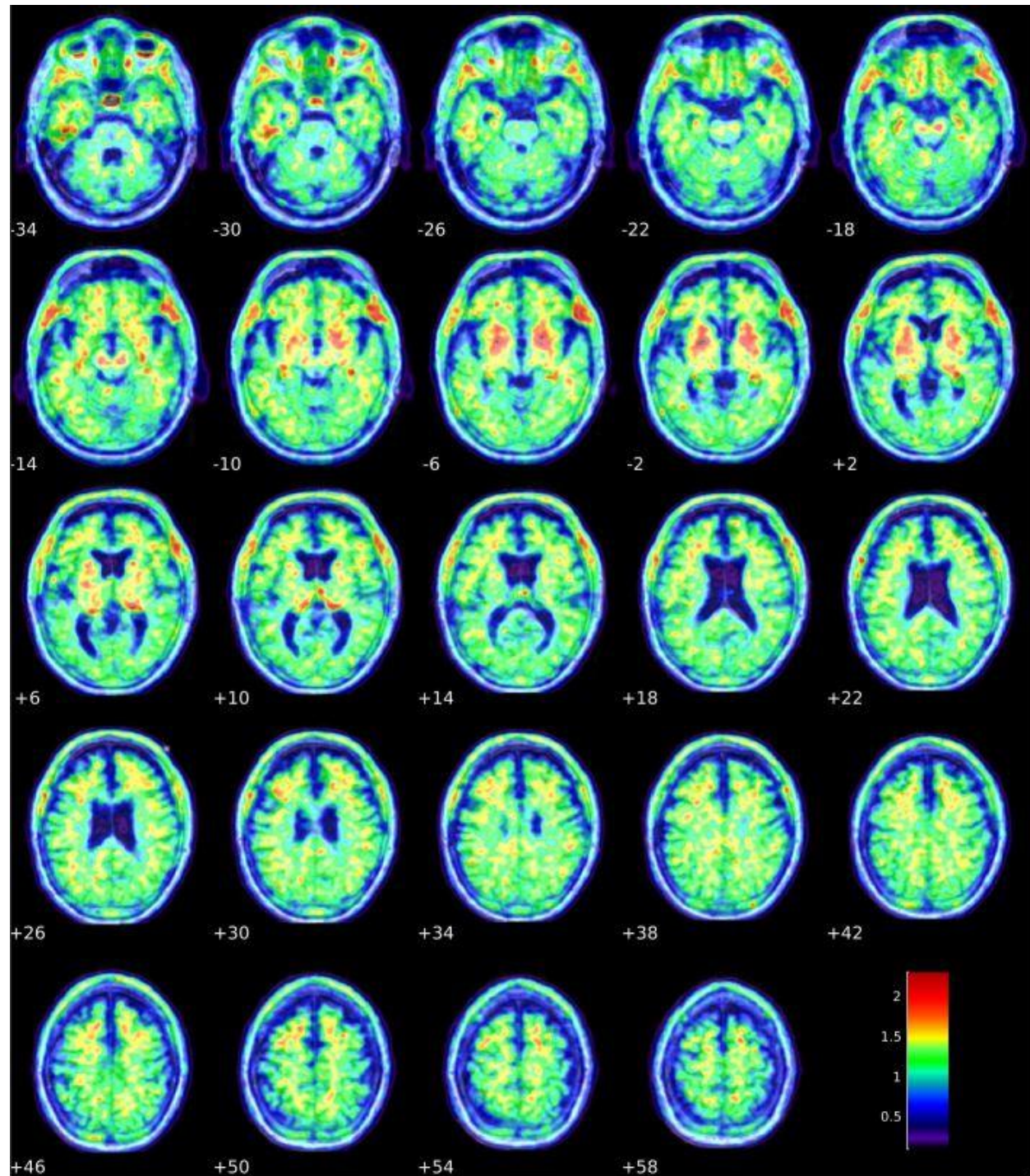

Patient #2

FDG-PET



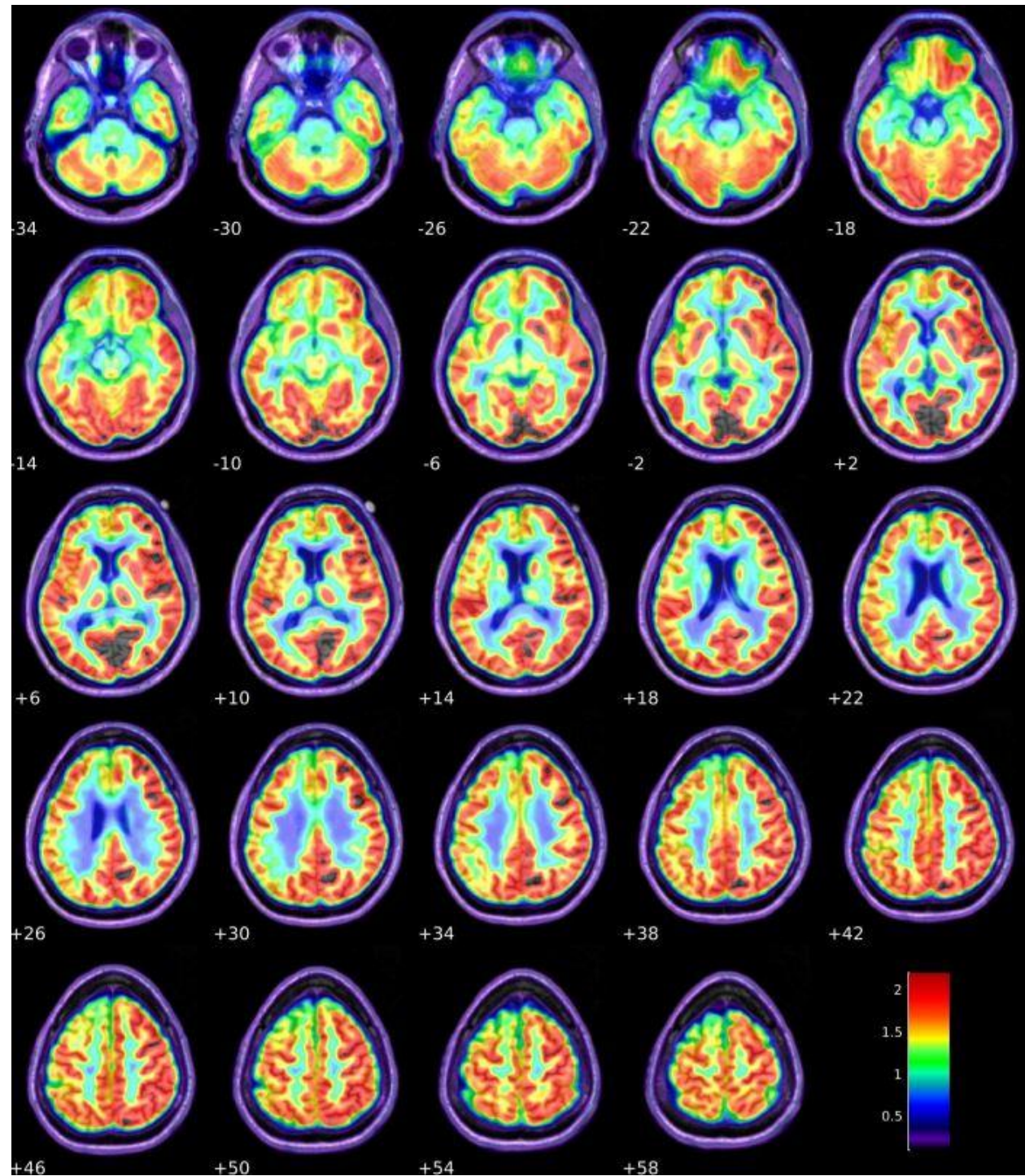

Patient #2

A β -PET (Pittsburgh compound B)



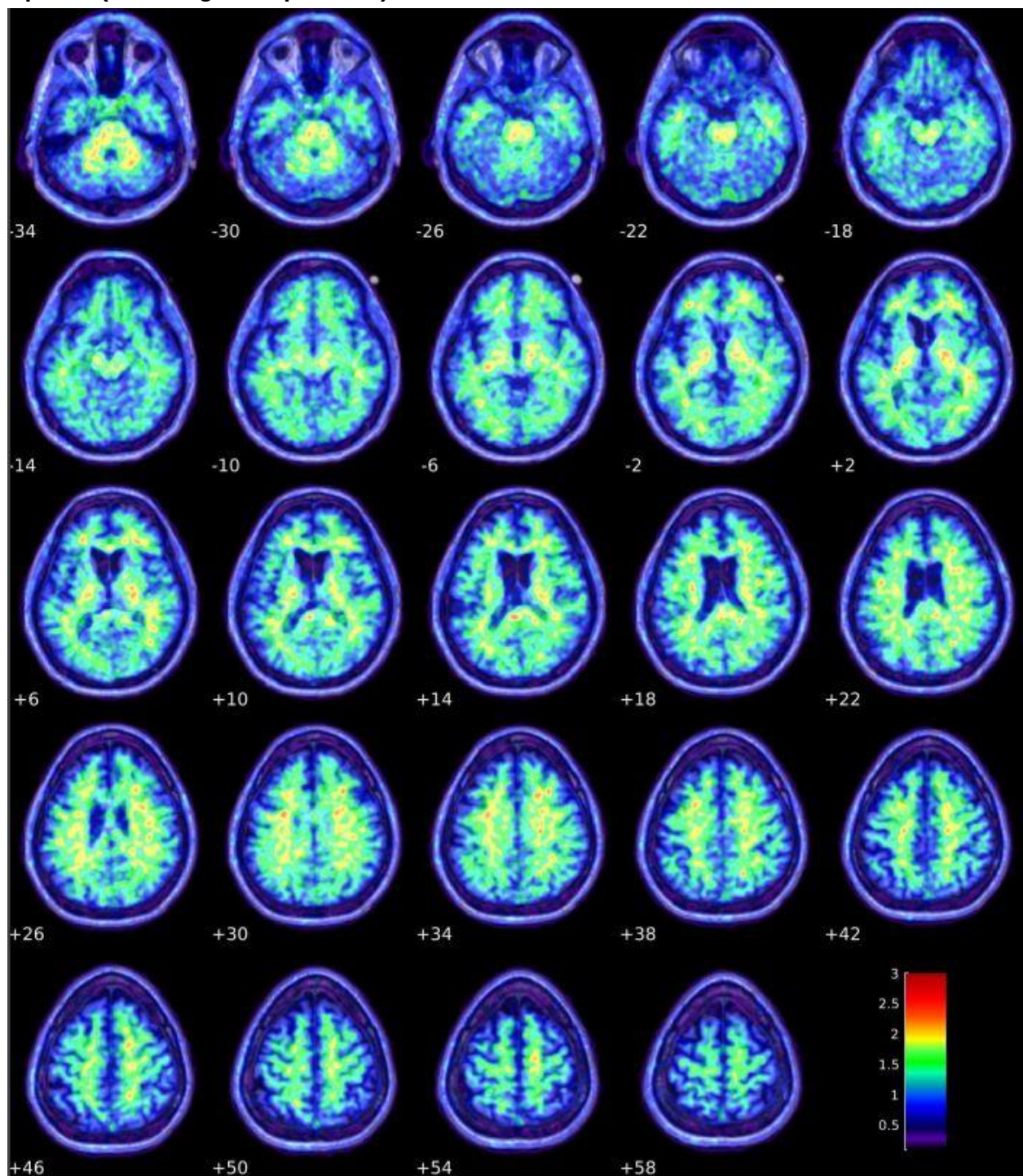

Patient #2

Tau-PET (Flortaucipir)

