Collagen



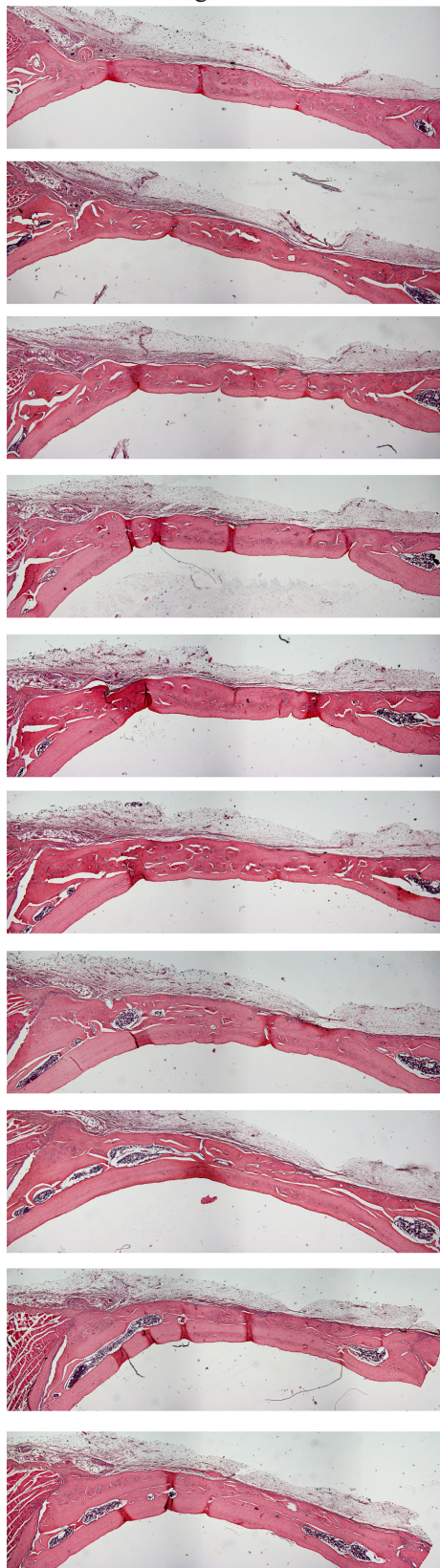

Collagen + AFSC



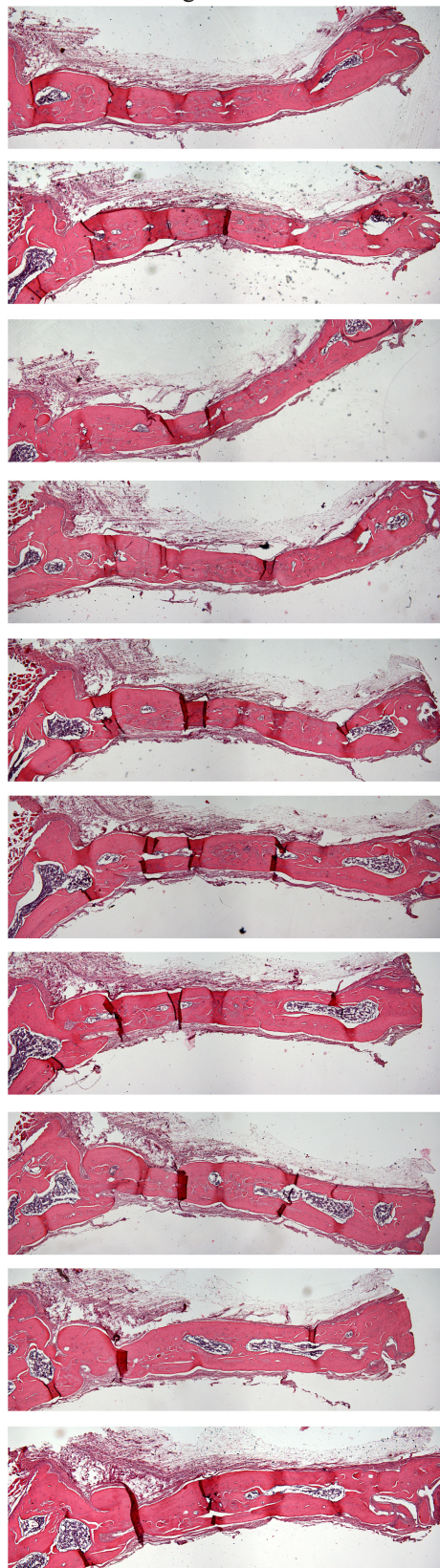

center

end

AD 1 Haematoxylin/eosin staining of transversal sections (10 μ m) of the whole cranial defect closed with collagen or collagen + AFSC constructs 8 weeks post-surgery. The ten sections shown for each construct were obtained from the center (top) to the end (bottom) for embedded samples.